



Case Report

Journal Homepage: <http://crp.tums.ac.ir>

Double Pylorus Presented with Upper Gastrointestinal Bleeding

Elham Zare¹, Maryam Anvari¹, Mahshid Mortazavi^{2*}

1. Department of Internal Medicine, Faculty of Medicine, Mashhad University of Medical Sciences, Mashhad, Iran.

2. MPH, McGill University, Montreal, Quebec, Canada.

Use your device to scan and read the article online



Citation Zare E, Anvari M, Mortazavi M. Double Pylorus Presented with Upper Gastrointestinal Bleeding. Case Reports in Clinical Practice. 2025; 10(1): 39-42. DOI:10.18502/crcp.v10i1.19479

Running Title Double Pylorus Gastrointestinal Bleeding

**Article info:****Received:** January 8, 2025**Revised:** January 29, 2025**Accepted:** February 17, 2025**Keywords:**Gastrointestinal bleeding;
Double pylorus**ABSTRACT**

Double pylorus is a rare endoscopic finding, often secondary to chronic peptic ulcer disease and mucosal fistulization. It may become evident incidentally or during an investigation of upper gastrointestinal (GI) bleeding. Our case was a hemodynamically unstable woman who presented with hematemesis. Gastroduodenoscopy revealed a double pylorus with a visible vessel in the bulb region. We successfully controlled the bleeding endoscopically, and the patient was discharged in stable condition. Double pylorus may rarely be observed in patients with recurrent or complicated peptic ulcers. Recognition of this anomaly is essential for appropriate management.

Introduction

Double pylorus, or gastroduodenal fistula, is a rare anatomical condition characterized by two channels between the gastric antrum and the duodenal bulb. While it may be congenital [1], most cases are acquired and occur mainly secondary to chronic peptic ulceration and fistula formation. The true incidence of the condition remains unclear, as it is often asymptomatic and may go undiagnosed for extended periods. The reported incidence rates range between 0.001% and 0.4% in upper gastrointestinal endoscopies [2, 3]. Some studies suggest an incidence of approximately 0.02% to 0.08%, with a higher occurrence in males [4, 5].

Many cases of double pylorus are asymptomatic and discovered incidentally during endoscopic procedures performed for other reasons. When symptoms are present, they may include epigastric pain, nausea, vomiting, and/or gastrointestinal bleeding.

In this report, we present a case of upper gastrointestinal bleeding with double pylorus.

Case Presentation

A woman in her 60s presented to the emergency department with multiple episodes of hematemesis. She had been a known case of rheumatoid arthritis for nearly 10 years. She was taking 5 mg of prednisone daily, but not regularly. The patient denied the use

* Corresponding Author:

Mahshid Mortazavi

Address: MPH, McGill University, Montreal, Quebec, Canada

E-mail: mahshid.mortazavi@mail.mcgill.ca

of nonsteroidal anti-inflammatory drugs (NSAIDs), any prior abdominal surgery, and any history of peptic ulcer disease. Upon admission, her physical examination revealed signs of hypovolemia, including cold sweating and pallor. She was hypotensive (BP 80/55 mmHg) and tachycardic (heart rate 120 beats per minute), with a hemoglobin level of 8.2 g/dL. She received intravenous fluids, type- and Rh-matched packed red blood cells, and a pantoprazole infusion.

Following stabilization, an urgent esophagogastroduodenoscopy was performed. The endoscopy revealed two openings between the gastric antrum and duodenal bulb, consistent with a double pylorus. The endoscope advanced through both ducts without resistance. (Figure 1) A non-bleeding visible vessel was identified at the bulb and successfully clamped with a hemoclip. No active bleeding was noted post-procedure. The patient remained hemodynamically stable and was discharged with oral PPI therapy and outpatient gastroenterology follow-up.

Discussion

Double pylorus (DP) is an uncommon endoscopic finding defined by two separate channels connecting the gastric antrum to the duodenal bulb [6]. This condition may be congenital or acquired, with the latter being significantly more common.

Congenital double pylorus (CDP) is extremely rare and thought to arise due to incomplete recanalization of the pyloric canal during embryonic development. Since its first description in 1971, only a handful of CDP cases have been reported in the literature [7]. Normal histology of both channels, a bridging muscular septum, the absence of peptic ulcer disease, and no radiologic or endoscopic signs of ulceration support a diagnosis of congenital double pylorus [8]. The presence of other congenital anomalies, such as heterotopic pancreatic tissue, pancreas divisum, or gastric duplication, may further support this diagnosis [9–11].

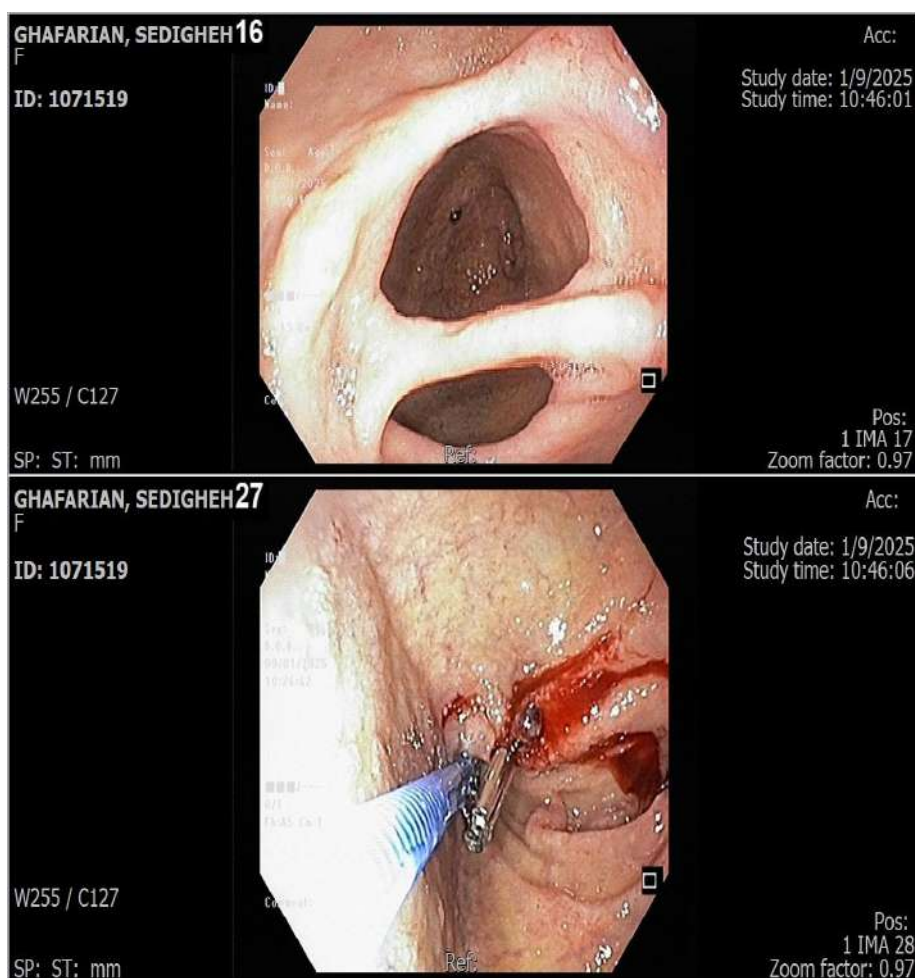

Fig. 1. A. Endoscopic view from the antrum demonstrating the anatomic pylorus (P) and antroduodenal fistula (F). B. A non-Bleeding visible vessel duodenal ulcer.

Acquired double pylorus (ADP), in contrast, typically results from a penetrating gastric or duodenal ulcer that forms a fistulous tract between the antrum and the duodenal bulb. The second duct is commonly located in the lesser curvature of the gastric antrum, near the anatomic pylorus, separated from the native pylorus by a mucosal bridge that is prone to ulceration. Although there were earlier reports, double pylorus was recognized as a distinct clinical entity starting in 1969 [6].

Factors suggested to be associated with ADP include peptic ulcer disease, long-term NSAID or corticosteroid use, *Helicobacter pylori* infection, and systemic conditions such as diabetes mellitus, cirrhosis, and autoimmune disorders [12–15]. While double-contrast imaging can reveal its presence, the appearance may mimic polyps or tumors. Endoscopy is the preferred diagnostic method, showing two openings in the pyloric region [13].

Management of DP depends on the underlying cause. In ADP, the focus is on treating the peptic ulcer with proton pump inhibitors, eradicating *H. pylori*, and withdrawing ulcerogenic drugs. Spontaneous closure is rare, and most fistulae remain open, though they may become functionally fused with the native pylorus over time. Endoscopic or surgical intervention is considered for patients with refractory symptoms and recurrent ulcers, and only if complications such as obstruction, bleeding, or perforation arise [5, 16].

Among the limited cases reported, gastrointestinal (GI) bleeding as the presenting symptom, manifesting as hematemesis or melena, is uncommon but clinically significant [17]. Peixoto et al. (2010) described a 73-year-old male with type 2 diabetes mellitus, chronic renal failure, hypertension, and chronic osteoarticular degenerative disease who was on long-term NSAID therapy. He presented with melena due to an active gastric ulcer that had formed a gastroduodenal fistula, resulting in a double pylorus. This case illustrates the role of chronic NSAID use in fistula formation and GI bleeding in patients with rheumatologic comorbidities [18].

Conclusion

This case highlights the importance of considering acquired double pylorus (ADP) in patients with underlying rheumatologic disease and corticosteroid use. It also emphasizes the critical role of endoscopy in establishing an accurate diagnosis.

Patient's Perspective

I was terrified when I saw blood and had to be rushed to the hospital. Thankfully, the doctors quickly identified the source and treated it during the endoscopy. I am feeling much better now and am grateful for the care I received.

Learning Points

- Double pylorus is a rare but important endoscopic finding, most often secondary to chronic peptic ulceration.
- It can present with upper gastrointestinal bleeding, sometimes requiring endoscopic intervention.
- Recognition during endoscopy is essential for accurate diagnosis, appropriate management, and structured follow-up.

Patient Consent

Obtained.

Ethical Considerations

Compliance with ethical guidelines

There were no ethical considerations to be considered in this article.

Funding

No funding was received to assist with the preparation of this manuscript.

Conflict of Interests

The authors have no conflict of interest to declare.

References

- [1] Wetscher G, Schwab G, Glaser K, Fend F, Bodner E, Pointner R. Dieulafoy lesion in a congenital double pylorus. *Endoscopy*. 1994;26(4):374-5. <https://doi.org/10.1055/s-2007-1009003>
- [2] Wiseman SM, Tan D, Hill HC. Double pylorus: an unusual endoscopic finding. *Endoscopy*. 2005;37(3):277. <https://doi.org/10.1055/s-2005-861016>

- [3] Chen QY, Chen Y, Liang, Wang J, Du Q, Cai JT, et al. Acquired double pylorus: a case report. *Asian Pac J Trop Med.* 2012;5(6):503-4. [https://doi.org/10.1016/S1995-7645\(12\)60087-X](https://doi.org/10.1016/S1995-7645(12)60087-X)
- [4] Kothandaraman KR, Kutty KP, Hawken KA, Barrowman JA. Double pylorus--in evolution. *J Clin Gastroenterol.* 1983;5(4):335-8. <https://doi.org/10.1097/00004836-198308000-00010>
- [5] Hu TH, Tsai TL, Hsu CC, Lu SN, Hsiao M, Changchien CS. Clinical characteristics of double pylorus. *Gastrointest Endosc.* 2001;54(4):464-70. <https://doi.org/10.1067/mge.2001.117543>
- [6] Smith VM, Tuttle KW. Gastroduodenal (pyloric) band. Endoscopic findings and the first reported case. *Gastroenterology.* 1969;56(2):331-6. [https://doi.org/10.1016/S0016-5085\(69\)80133-2](https://doi.org/10.1016/S0016-5085(69)80133-2)
- [7] Christien G, Branthomme JM, Volny L, Deschamps P, Morice A. [Double pylorus: a congenital malformation] *Sem Hop.* 1971;47(23):1485-8.
- [8] Mylonas A, Papaziogas B, Paraskevas G, Fragos E, Gigis P, Papaziogas T. Congenital double pyloric ostium in the adult. *Surg Endosc.* 2002;16(11):1639. <https://doi.org/10.1007/s00464-002-4204-7>
- [9] Wolters VM, Nikkels PG, Van Der Zee DC, Kramer PP, De Schryver JE, Reijnen IG, et al. A gastric diverticulum containing pancreatic tissue and presenting as congenital double pylorus: case report and review of the literature. *J Pediatr Gastroenterol Nutr.* 2001;33(1):89-91. <https://doi.org/10.1002/j.1536-4801.2001.tb07409.x>
- [10] Sisman G. Concomitant pancreas divisum and double pylorus: a case report. *JOP.* 2014;15(6):632-4.
- [11] Fousekis F, Aggeli P, Kotsaftis P, Pappas-Gogos G. Double Pylorus: Report of a Case With Endoscopic Follow-Up and Review of the Literature. *Gastroenterol Res.* 2018;11(2):154-6. <https://doi.org/10.14740/gr960w>
- [12] Fattahi MR, Homayoon K, Hamidpour L. Double Pylorus in a Cirrhotic Patient: A Case Report and Review of the Literature. *Middle East J Dig Dis.* 2012;4(2):130-2.
- [13] Atiq O, Abrams G. CASE STUDY IN GASTROENTEROLOGY & HEPATOLOGY: An Uncommon Complication of Peptic Ulcer Disease. *Gastroenterol Hepatol (N Y).* 2014;10(5):333-4.
- [14] Lei JJ, Zhou L, Liu Q, Xu CF. Acquired double pylorus: Clinical and endoscopic characteristics and four-year follow-up observations. *World J Gastroenterol.* 2016;22(6):2153-8. <https://doi.org/10.3748/wjg.v22.i6.2153>
- [15] Akazawa Y, Mizuta Y, Osabe M, Nakamura T, Morikawa S, Isomoto H, et al. A Case of Double Pylorus Caused by Recurrent Gastric Ulcers: A Long-Term Endoscopic Observation. *Dig Dis Sci.* 2005;50(11):2125-8. <https://doi.org/10.1007/s10620-005-3018-6>
- [16] Goh BK, Tan HK. Double pylorus. *Am J Surg.* 2006;191(4):515-6. <https://doi.org/10.1016/j.amjsurg.2005.10.024>
- [17] Oktaricha H, Miftahussurur M. Double Pylorus in Upper Gastrointestinal Bleeding. *Case Rep Gastroenterol.* 2021;15(1):332-7. <https://doi.org/10.1159/000513804>
- [18] Peixoto P, Sadio A, Cancela E, Castanheira A, Ministro P, Silva AT, et al. Acute upper bleeding due to an unusual complication of peptic ulcer disease - double pylorus. *Rev Esp Enferm Dig.* 2010;102(7):451-3. <https://doi.org/10.4321/S1130-01082010000700012>