



## Kallmann Syndrome and X-linked Ichthyosis Caused by Translocation Between Chromosomes X and Y: A Case Report

Haseena Sait<sup>1</sup>, Priyanka Srivastava<sup>2</sup>, Preeti Dabadghao<sup>3</sup>, Shubha R Phadke<sup>1\*</sup>

1- Department of Medical Genetics, Sanjay Gandhi Postgraduate Institute of Medical Sciences, Lucknow, India

2- Genetic Metabolic Unit, Department of Pediatrics, Post Graduate Institute of Medical Education and Research, Chandigarh, India

3- Department of Endocrinology, Sanjay Gandhi Postgraduate Institute of Medical Sciences, Lucknow, India

### Abstract

**Background:** Xp22.3 region is characterized by low frequency of interspersed repeats and low GC content. Several clinically important genes including ANOS1 (KAL1) reside in this region. This gene was first identified due to translocation between chromosomes X and Y in a patient with Kallmann syndrome.

**Case Presentation:** A 20 year old male presented with complaints of delayed secondary sexual characteristics, impaired sense of smell, and poor scholastic performance. On examination, he had short stature (151 cm; <3rd centile). His sexual maturity corresponded to Tanner stage 3. Stretched penile length was 3.6 cm (<3rd centile). Right testis was undescended with low left testicular volume (12 ml). There was mild ichthyosis over abdomen and back. He had hyposmia, hoarse voice, and synkinesia. Investigations were suggestive of hypogonadotropic hypogonadism. Karyotype revealed an extra chromosomal material on p arm of chromosome X (46,Xp+,Y). On cytogenetic microarray, deletion of 8.3 Mb on Xp22.33 region and duplication of 12.8 Mb on Yq11.22 region were identified. The breakpoint on X chromosome resulted in deletion of exons 7-14 of ANOS1 gene and complete STS, NLGN4X, ARSL (ARSE), SHOX, and VCX genes.

**Conclusion:** Patients diagnosed with Kallmann syndrome should receive careful clinical evaluation to detect presence of a contiguous gene syndrome.

**Keywords:** Hypogonadism, Hyposmia, Ichthyosis, Kallmann syndrome, Stunting.

**To cite this article:** Sait H, Srivastava P, Dabadghao P, Phadke SR. Kallmann Syndrome and X-linked Ichthyosis Caused by Translocation Between Chromosomes X and Y: A Case Report. *J Reprod Infertil.* 2021;22(4):302-306. <http://dx.doi.org/10.18502/jri.v22i4.7657>.

\* Corresponding Author:  
Shubha R Phadke,  
Department of Medical  
Genetics, Sanjay Gandhi  
Postgraduate  
Institute of Medical  
Sciences, Lucknow, India  
E-mail:  
[drshubharaophadke@gmail.com](mailto:drshubharaophadke@gmail.com)

Received: Aug. 28, 2020

Accepted: Dec. 15, 2020

### Introduction

Large terminal or interstitial deletions of the Xp22.3 region involving ANOS1 (KAL1) and adjacent genes results in "contiguous gene syndrome". The rare co-occurrence of Kallmann syndrome and X-linked ichthyosis can be explained by this phenomenon. In this report, a case of Kallmann syndrome was described which is caused by deletion of exons 7-14 of ANOS1 gene due to an unbalanced translocation between chromosomes X and Y. This translocation resulted in 12.8 Mb duplication of Yq chromosome and 8.3 Mb deletion of Xp chromosome. Other clinically significant genes present in the deleted re-

ion were STS, NLGN4X, ARSL (ARSE), SHOX, and VCX.

### Case Presentation

A 20 year old male (Figures 1A and B) was referred to the department of medical genetics of a tertiary care institute on the 16th of June, 2018. His chief complaints were delayed secondary sexual characteristics, impaired sense of smell, and poor scholastic performance. He was born of non-consanguineous marriage. Family history was not significant. His weight was 60 kg (0 SD) and height was 151 cm (<-3 Z score). He had narrow



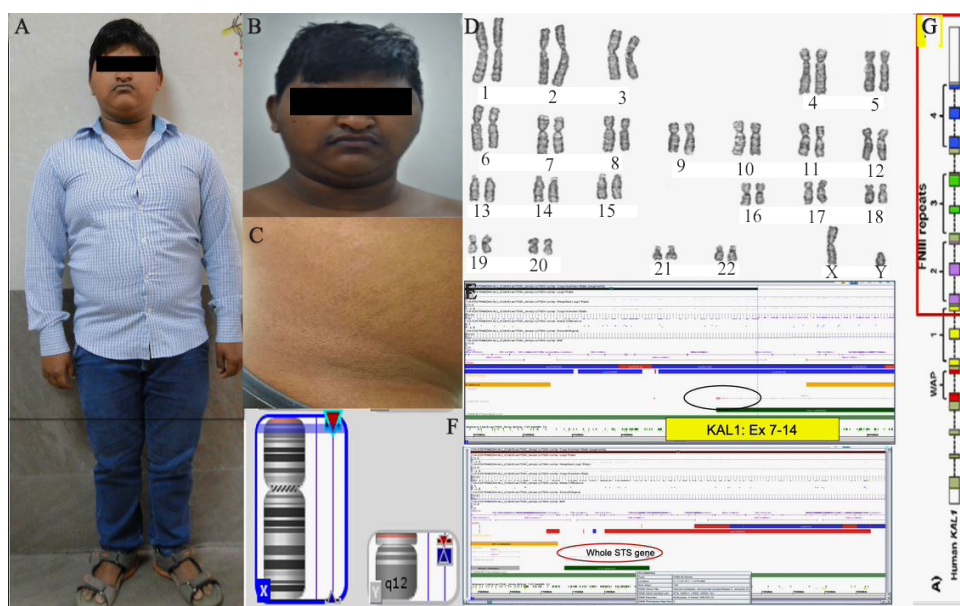

**Figure 1.** A, B) Patient with Kallmann syndrome, C) Mild ichthyosiform lesion in the abdomen, D) Karyotype report of the patient showing extra material on p arm of chromosome X, E) Cytogenetic microarray of the patient showing complete deletion of STS gene and partial deletion of ANOS1 (KAL1) gene, respectively, F) Ideograms of chromosomes X and Y showing deleted (Red inverted triangle) and duplicated segments (Blue triangle) on chromosomes X and Y, G) Diagrammatic representation of breakpoint on X chromosomes showing deletions of exons 7-14 of ANOS1 gene

palpebral fissures, eunuchoid appearance, gynecostasia, and sexual maturity rating corresponded to Tanner stage 3. His right testis was not identified in the scrotum or inguinal canal and left testicular volume was low (12 ml). Stretched penile length was 3.6 cm (<3rd centile). Mild ichthyosis on abdomen (Figure 1C) and back was observed. He did not have any significant facial dysmorphism or any other malformation. Central nervous system examination revealed hyposmia, hoarse voice, and synkinesia of hands.

Endocrinological evaluation was suggestive of hypogonadotropic hypogonadism [FSH: 0.733 IU/L, LH: <0.1 IU/L (normal value: 1.7-8.6) and testosterone: 5.59 nmol/L (normal value: 8.6-29)]. Skeletal survey did not reveal any significant findings. Karyotype from peripheral blood lymphocytes was performed and an extra material on p arm of chromosome X was identified (46,Xp+,Y) (Figure 1D). DNA was extracted from peripheral blood and cytogenetic microarray was performed by Cytoscan 750 K array kit (Affymetrix, USA). A 8.3 Mb deletion on short arm of chromosome X {arr[hg19] Xp22.33p22.31(168,551-8,538,809)} including 37 OMIM genes and a 12.8 Mb duplication on long arm of chromosome Y {arr[hg19] Yq11.221q11.23(15,999,473-28,799,654)} including 25 OMIM genes were identified (Figures 1E and

F). The breakpoint on X chromosome resulted in deletion of important and clinically relevant genes including ANOS1 (KAL1) gene (7th-14th exon), STS gene, and 4 other genes including SHOX, ARSL (ARSE), NLGN4X, and VCX (Figure 1F). The duplicated Y segment contained only one clinically important gene namely, DAZ1. Duplication of DAZ1 has not been implicated in any disease causation. Parental blood samples were not available to identify the inherited characteristics of this chromosomal aberration. However, both parents were clinically normal and fertile.

### Discussion

Identification of contiguous gene syndromes has led to the establishment of chromosomal location of a number of disease loci. The Xp22.3 region is characterized by low frequency of interspersed repeats and a low GC content. This region contains several important genes including ANOS1 (KAL1), STS, PNPLA4, NLGN4X, ARSL (ARSE), SHOX, and VCX cluster (1). A large region of homologous sequences has been identified on Xp22.3 and Yq11 chromosomes. This sequence similarity often facilitates aberrant X-Y pairing during male meiosis and causes X-Y translocation. This in turn results in terminal or interstitial deletions of Xp22.3 region (2). The first case of

X-Y translocation was observed in a female with reproductive failure (3) and in a male with severe mental retardation and short stature (4).

The preliminary investigation in our patient with karyotype revealed an extra material on the p arm of X chromosome. Cytogenetic microarray confirmed the origin of this material to be a duplicated segment of long arm of Y chromosome. It also delineated the exact region of breakpoint on the X chromosome due to this translocation and deletion of clinically important genes like ANOS1 (KAL1), STS, and other genes. The parents' karyotype was not done but the derivative chromosome of this

character is unlikely to be inherited as its presence will cause infertility in XX or XY individual. Individual with der(X), X will have phenotype of Klinefelter syndrome while a male with der(X), Y will be infertile like our patient.

The X-linked form of Kallmann syndrome was mapped to Xp22.3 region. Studies have described patients with variable deletions of distal short arm of chromosome resulting in complex clinical features combining Kallmann syndrome, X-linked ichthyosis, chondrodysplasia punctata, ocular albinism, short stature, and mental retardation (Table 1). In our study, the patient predominantly had

**Table 1.** Review of literature on clinical features of patients and molecular techniques used in contiguous gene syndrome

Age	Karyotype	Techniques for delineation of chromosomal abnormality	Relevant Deleted genes	Hypo gonadism	Anosmia	Ichthyosis	CDP	XMR	Short stature	Deafness	Other abnormalities	Reference and year
9 years	46,Y,del(X)(p22.3)	Southern blotting and pulsed field gel electrophoresis	CDPX1, STS, KAL, OAI gene	+	+	+	+	+	+	-	Ocular albinism	Meindl et al (6) (1993)
13 years												
14 years	Normal	PCR	STS KAL	+	+	+	-	-	-	-	Renal aplasia/hypoplasia	A Klink et al. (7) (1994)
41 years												
23 years		Southern blotting for STS gene PCR for KAL1 gene	STS KAL (from 2 <sup>nd</sup> exon)	+	+	+	-	-	-	-	-	
19	Not done	Southern blotting for STS gene	STS KAL (from 2 <sup>nd</sup> exon)	+	+	+	-	-	-	-	-	G Parenti (8) (1995)
18		Southern blotting for STS gene PCR for KAL1 gene	STS	-	+(Mild)	+	-	-	-	-	-	
20 years	46,XY	PCR using STS and KAL primers	KAL (1 <sup>st</sup> 3 exons) STS	+	+	+	-	-	-	-	-	Nunez et al (9) (1998)
13 years	46,XY	Array-CGH FISH for Xp22.32 PCR	5.5 Mb del (X) (p22.31p22.33) No signal No amplification			+	-	-	-	+	ADHD	Lonardo et al. (10) 2007
13.5 years	46,Y,del(X)(p22.2)	Whole genome 2.7M array	9.7 Mb deletion at Xp22.2pter SHOX CDPX1 NLGN4 STS KAL1 GPR143	+	+	+	+	+(mild)	+	-	Cleft lip ocular albinism rhizomelia with madelung deformity	Cho (11) (2012)
39 years	46,XY	Microarray based CGH	4.7Mb loss on Xp22.32 p22.31 KAL, STS	+	+	+	-	-	-	-	-	Raso et al (12) (2017)
6 months	46,XY	Microarray based CGH	2.7Mb loss within Xp22.31 KAL (exon 8-14), STS	+	+	+	-	-	-	-	Right renal aplasia and left hydronephrosis	Nagai et al. (13) (2017)

Downloaded from ht

**Table 2.** Genes deleted due to Xp22.33p22.31 involvement and findings in our patient

Clinically significant genes	Associated disorder	Findings in our patient
ANOS1 (exon 7-14)	Kallmann syndrome	Hypogonadotrophic hypogonadism, hyposmia, sykniesia of hands suggestive of Kallmann syndrome
STS	Ichthyosis, X-linked	Mild ichthyosis on abdomen and back
NLGN4X	Mental retardation, X-linked	Poor scholastic performance and mild intellectual disability
ARSE	Chondrodysplasia punctate, X-linked *	No characteristic facies or brachytelephalangy or skeletal findings Short stature and cognitive abnormality is present
SHOX #	Short stature, idiopathic familial Leri-Weill dyschondrosteosis Langer mesomelic dysplasia	No evidence of mesomelia or madelung deformity. Short stature is present

\* The characteristic epiphyseal stippling disappears after 3 years of age and other skeletal findings improve by adulthood. Incomplete penetrance seen

# Clinical expression is highly variable and becomes more pronounced with age

clinical features of Kallmann syndrome and ichthyosis. Other clinical findings observed in our patient and the probable genes involved are tabulated (Table 2).

Moreover, an attempt was made in this study to review the literature to identify the cases of Kallmann syndrome caused by chromosomal aberrations (Table 1). Ballabio et al. (5) were the first group who confirmed the hypothesis of contiguous gene syndrome in deletions involving distal short arm of chromosome X and constructed a disease map of this region. They enrolled 16 male patients showing variable deletions in Xp22-pter region identified on the karyotype and then used specific molecular probes and southern blotting technique to refine the chromosomal region of Kallmann syndrome and other disease genes. However, cytogenetic microarray was employed in only three recently reported cases to confirm the involvement of contiguous genes in this region (Table 1).

The 8.3 Mb deletion on Xp22.3 region in our case is the second largest deletion reported till date amongst the cases of Kallmann syndrome caused by chromosomal aberrations. While majority of cases reported in literature show the complete deletion of KAL1 gene, few case reports have also described partial gene deletions (Table 1) in Kallman syndrome similar to our case.

### Conclusion

To conclude, patients presenting with features of Kallmann syndrome should be carefully evaluated for other clinical features like ichthyosis and short stature. This would further help in tailoring the investigational approach for this disorder and screening for other comorbidities.

### Acknowledgement

We thank the patient and his family for their support.

### Conflict of Interest

Authors declare no conflict of interest.

### References

- Ross MT, Grafham DV, Coffey AJ, Scherer S, McLay K, Muzny D, et al. The DNA sequence of the human X chromosome. *Nature*. 2005;434(7031):325-37.
- Guioli S, Incerti B, Zanaria E, Bardoni B, Franco B, Taylor K, et al. Kallmann syndrome due to a translocation resulting in an X/Y fusion gene. *Nat Genet*. 1992;1(5):337-40.
- Khudr G, Benirschke K, Judd HL, Strauss J. Y to X translocation in a woman with reproductive failure. a new rearrangement. *JAMA*. 1973;226(5):544-9.
- Bernstein R, Wagner J, Isdale J, Nurse GT, Lane AB, Jenkins T. X-Y translocation in a retarded phenotypic male. Clinical, cytogenetic, biochemical, and serogenetic studies. *J Med Genet*. 1978;15(6):466-74.
- Ballabio A, Bardoni B, Carozzo R, Andria G, Bick D, Campbell L, et al. Contiguous gene syndromes due to deletions in the distal short arm of the human X chromosome. *Proc Natl Acad Sci USA*. 1989;86(24):10001-5.
- Meindl A, Hosenfeld D, Bruckl W, Schuffenhauer S, Jenderny J, Backsulin, et al. Analysis of a terminal Xp22.3 deletion in a patient with six monogenic disorders: implications for the mapping of X linked ocular albinism. *J Med Genet*. 1993;30(10):838-42.
- Klink A, Meindl A, Hellbrand H, Rappold GA. A patient with an interstitial deletion in Xp22.3 locates

- the gene for X linked recessive chondrodysplasia punctata to within a one megabase interval. *Hum Genet.* 1994;93(4):463-6.
8. Parenti G, Rizzolo MG, Ghezzi M, Di Maio S, Sperandio MP, Incerti B, et al. Variable penetrance of hypogonadism in a sibship with Kallmann syndrome due to a deletion of the KAL1 gene. *Am J Med Genet.* 1995;57(3):476-8.
  9. Maya-Núñez G, Cuevas-Covarrubias S, Carlos Zen-teno J, Ulloa-Aguirre A, Kofman-Alfaro S, Pablo Méndez JP. Contiguous gene syndrome due to deletion of the first three exons of the Kallmann gene and complete deletion of the steroid sulphatase gene. *Clin Endocrinol (Oxf).* 1998;48(6):713-8.
  10. Lonardo F, Parenti G, Luquetti DV, Annunziata I, Monica MD, Perone L, et al. Contiguous gene syndrome due to an interstitial deletion in Xp22.3 in a boy with ichthyosis, chondrodysplasia punctate, mental retardation and ADHD. *Eur J Med Genet.* 2007;50(4):301-8.
  11. Cho EH, Kim SY, Kim JK. A case of 9.7 Mb terminal Xp deletion including OA1 locus associated with contiguous gene syndrome. *J Korean Med Sci.* 2012;27(10):1273-7.
  12. Berges-Raso I, Giménez-Palop O, Gabau E, Capel I, Caixàs A, Rigla M. Kallmann syndrome and ichthyosis: a case of contiguous gene deletion syndrome. *Endocrinol Diabetes Metab Case Rep.* 2017; 2017:EDM170083.
  13. Nagai K, Shima H, Kamimura M, Kanno J, Suzuki E, Ishiguro A, et al. Xp22.31 microdeletion due to microhomology-mediated break-induced replication in a boy with contiguous gene deletion syndrome. *Cytogenet Genome Res.* 2017;151(1):1-4.