



Malignant transformation of leiomyoma of the mandible into leiomyosarcoma: A case report

Masoud Fallahi Motlagh ^{1*}, Yousef Janbaz ², Zahra Mirzaei ³

1. Consultant in Maxillofacial Surgery, Azarbayjan Hospital, Urmia, Iran.

2. Private Practice, Oral & Maxillofacial Pathologist.

3. Department of Oral & Maxillofacial Disease, Medical Sciences of Urmia University, Urmia, Iran.

ARTICLE INFO

Article Type: Case Report

Received: 1 Jun. 2019

Revised: 2 Aug. 2019

Accepted: 21 Sep. 2019

*Corresponding author:

Masoud Fallahi Motlagh

Consultant in Maxillofacial Surgery, Azarbayjan Hospital, Urmia, Iran.

Tel: +98-44-32754981

Fax: +98-44-32754981

Email: m_fallahi_m@yahoo.com

ABSTRACT

Leiomyosarcoma (LMS) is an uncommon malignant spindle cell tumor of the head and neck region. It is extremely rare in the oral cavity that arises from smooth muscle differentiation. It may arise as primary, radiation-associated, or metastatic tumor. The clinical appearance of these tumors can be deceptively benign and can be mistaken for non-malignant conditions. Here We present a case with atypical leiomyoma of the mandible in a 40-year-old man who referred with complaint of pain and swelling in his jaw. He underwent surgery and histology and immunohistochemistry studies confirmed the diagnosis. After 6 months recurrence occurred. Histologic examination confirmed leiomyosarcoma so he was managed with surgical excision followed by radiotherapy and chemotherapy without any recurrence or metastasis after 2 years of follow-up.

Keywords: Leiomyosarcoma; Mandible; Spindle cell tumor.

Introduction

Leiomyosarcoma is a malignant neoplasm of mesenchymal origin, which occurs commonly in the uterus and gastrointestinal tract of adults. Because the paucity of smooth muscle content, occurrence of this neoplasm in the oral cavity is extremely rare [1,2]. It accounts for only 4% of the head and neck sarcomas [3]. In the oral cavity, most of the cases are seen in the mandible, maxilla, tongue, cheek, hard and soft palate, floor of the mouth and lip [4].

Clinically, it is very aggressive, and the prognosis is poor [5]. Immunohistochemical assay for actin, desmin,

HHF 35 and vimentin helps in confirming the diagnosis of leiomyosarcoma [6]. This paper discusses an unusual case of atypical leiomyoma of the oral cavity with transforming into leiomyosarcoma. Although it has been reported in the uterus [7] but we can't find the same report in the oral cavity.

Case report

A 40 y/o man refers to our clinic with swelling in the oral cavity with duration of six weeks associated with moderate pain. He wasn't a tobacco smoker and past medi-

cal history wasn't significant. Extra oral examination was normal and no palpable lymph node was found in cervical examination. On intraoral examination a gingival bulging and proliferation was seen with normal overlying mucosa and without any ulceration (Fig. 1). The patient didn't have trismus. His laboratory tests were normal.

The panoramic radiograph revealed a lucent, ill-defined lesion extending from left central incisor to molar region (Fig. 2). CT scan showed radiolucency that has destructed borders without obvious expansion (Fig. 3). He underwent an incisional biopsy under local anesthesia. Section showed a nonencapsulated soft tissue tumor that consists of spindle shape cell that formed herring bone pattern and interlacing fascicles. Surface epithelium demonstrates ulcerative parakeratinized stratified squamous epithelium with elongated reteridges. The cells demonstrate cigar-shape morphology with acidophilic cytoplasm, minimal nuclear atypia, eosinophilic nucleoli, low mitotic activity (5-7/10HPF) with occasional atypic-looking configuration. No coagulative necrosis was seen (Fig. 4). Immunohistochemistry (IHC) staining was positive for SMA, Vimentin and positive in 25-28% of neoplastic cells for k167 and faintly positive in some tumoral cells for Myogenin. It was negative for PCK and CD34. Final diagnosis based on Kempson criteria was atypical leiomyoma with low risk of recurrence (AL_LRR).

So the patient underwent complete excision of the tumor with safe margins. Histological examination of main specimens confirmed the diagnosis. 27_30% of neoplastic cells positive for K167, and this indicate the malignant potential of tumor so long term follow up is necessary. The patient came back after six months for follow up and he complained about pain. Cbct revealed destruction in mandible (Fig. 5). Growing of the tumor was fast and it grew up about 3x5cm in a few days. The patient was candidate for surgery and before starting surgery frozen section study revealed spindle cells and malignancy so the patient underwent resection of the mandible and neck dissection and overlying soft tissue with 1cm safe margin and reconstructed with reconstruction plate and Submental flap (Fig. 6).

Microscopic examination revealed a malignant mesenchymal tumor that was composed of spindle cell proliferation forming rough bundles and fascicles with interlacing pattern. Scattered abnormal mitotic figure were also present (Fig. 7). Immunohistochemistry study for KI67 showed positive up to 50% of neoplastic cells and strongly positive for SMA and Vimentin (Fig.

8). Notumoral necrosis was observed. Then the patient went on chemotherapy in the local hospital, and two year follow-up showed no recurrence of tumor.



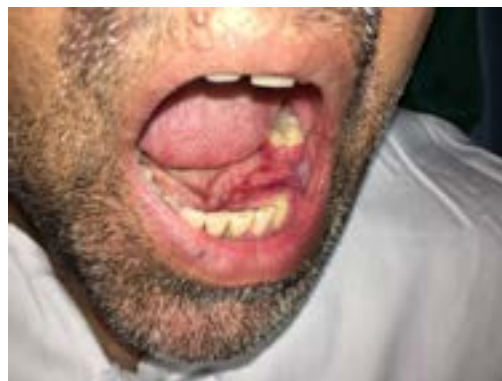

Fig 1. A proliferative lesion without any ulceration in the gingiva.



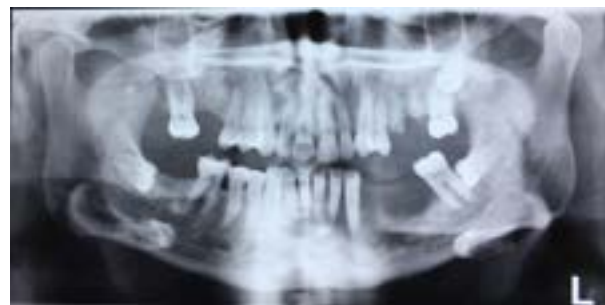

Fig 2. Panoramic radiograph revealed a radiolucent, ill- defined lesion extending from left central incisor to molar region.

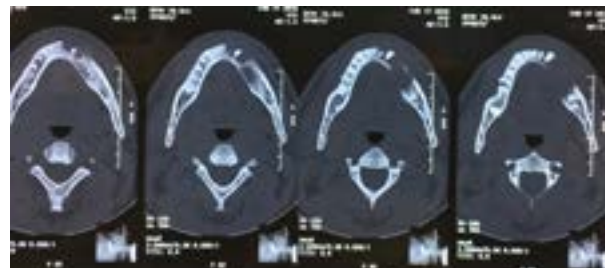

Fig 3. Ct scan shows destruction of the mandibular bone without any expansion.

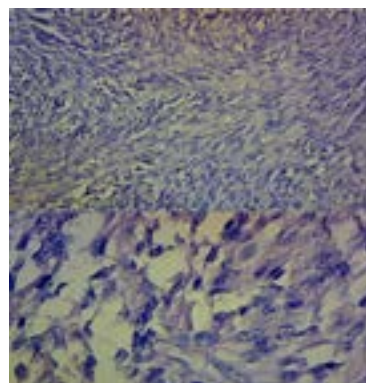

Fig 4. Microscopic view of atypical leiomyoma. Sections show a non-encapsulated soft tissue tumor that

consist of spindle shape cell that formed herring bone pattern and interlacing fascicles. The cells demonstrate cigar_shape morphology with acidophilic cytoplasm, nuclear atypia, eosinophilic nucleoli, high mitotic activity with occasional atypic-looking configuration.

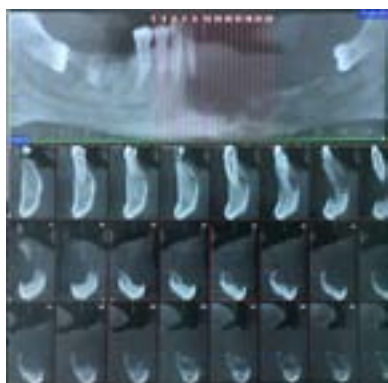

Fig 5. Cbct from mandibular bone shows recurrence has occurred in the left side.

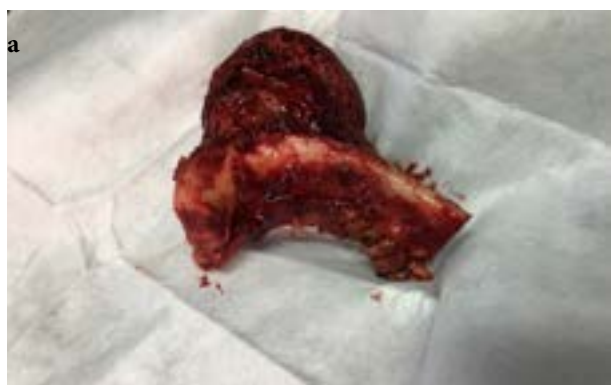

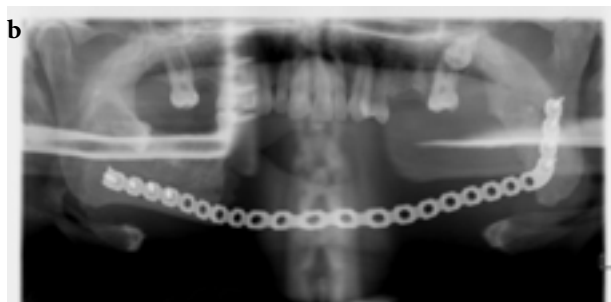

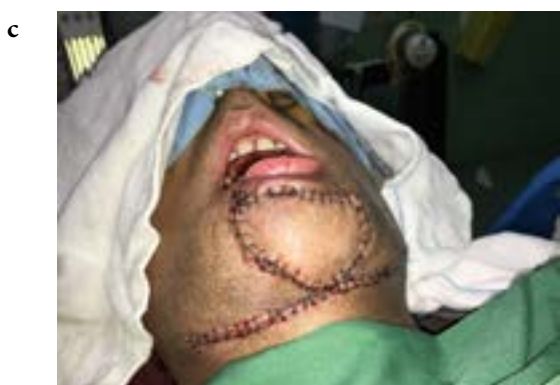

Fig 6. The tumor was resected (a) and reconstruction was done by reconstruction plate and submental flap (b,c).

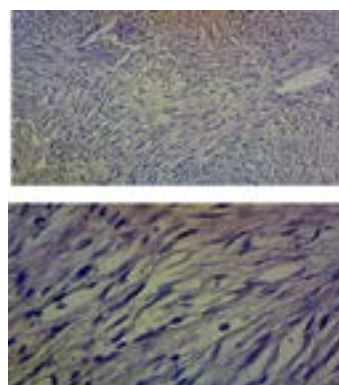

Fig 7. Microscopic examination revealed a malignant mesenchymal tumor that was composed of spindle cell proliferation forming rough bundles and fascicles with interlacing pattern. Scattered abnormal mitotic figures were also present.



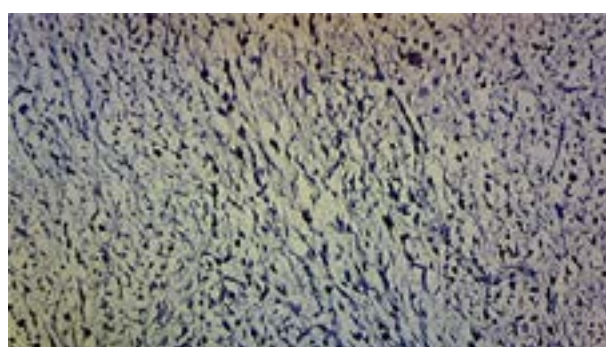

KI67: Up to 50% of neoplastic cells are positive (a).



SMA: Strongly positive (b).



Vimentin: Strongly positive (c).

Fig 8. Immono histo chemistry staining.

Discussion

LMS is an uncommon malignant mesenchymal neoplasm originating from smooth muscle. It occurs frequently in the gastrointestinal tract and uterus but oral LMS is very rare. The rarity of this neoplasm in the oral cavity can be attributed to the paucity of smooth muscle at this site. Only 3–7% of LMS cases occur in head and neck region [8]. However, when present in the head and neck region, they are usually occurred in cheek, mandible, gingiva, maxilla, floor of the mouth, tongue, soft and hard palate mucosa [9,10]. The most frequent regions in the intraoral locations of these tumors are as follows: buccal mucosa and mandible [11,12]. In our case it occurred in the mandible and including the current case, only 9 cases have been reported in the mandible. Mandibular canal may also be the site of origin in some cases of mandibular involvement [13].

The possibility of a metastatic LMS to the oral cavity from other primary sites should always be considered [14]. There are several reports of metastatic oral LMS [15,16]. In the case reported here, the examination of other organs failed to reveal any abnormality. We therefore concluded that this lesion was primary oral LMS. Oral LMS tends to metastasize to cervical nodes, lung and liver, unlike the LMS in other soft tissues, which rarely has nodal involvement [17]. There is no age and sex predilection [11,18]. Youngest reported case is a 1 year old and the oldest is 88 years. Higher incidence is supposed to occur among the middle age or elderly [19,20].

The cause of LMS is still uncertain, although association with trauma, estrogen therapy, ionizing radiation, and Epstein–Barr virus has been documented in the literatures [1]. The incidence of sarcomas in patients operated for uterin leiomyomas is 0.23% [21]. leiomyosarcoma arising in leiomyoma in oral region have not been reported in the literature. Clinically, LMS often presents as a rapidly growing, painless, well circumscribed mass, adhered firmly to the surrounding tissues which sometimes may be ulcerated. in our case the patient had pain probably because location of the tumor nearby mental foramen [22]. Due to nonspecific clinical presentation, diagnosis of LMS is based primarily on pathologic criteria. Difficulty in the microscopic diagnosis of LMS, especially in its differentiation from leiomyoma, has been widely recognized [17]. Immunohistochemistry or electron microscopy must be carried out to achieve more specific differential diagnosis [23]. The histological criteria include the

presence of pleomorphism, bizarre cell forms, pattern of interlacing bundles of smooth muscle cells, and high mitotic rate [24].

Although histologic features such as atypia, cellularity and necrosis are correlated with malignancy, the number of mitoses per high-power field (HPF) seems to represent the most reliable criterion of malignancy [14]. Immunohistochemical study of LMS was consistently positive for alpha smooth muscle actin, vimentin, desmin, and negative for S-100 protein and cytokeratins [25]. These histopathological features along with immunohistochemical profiles aid in differentiating LMS from other similar spindle cell malignancies like malignant fibrous histiocytoma, fibrosarcoma, etc., When LMS is identified, it is necessary to determine whether the lesion is primary or secondary. As a general rule, the likelihood of distant metastasis is related to histological grade and tumor size; the larger and higher grade lesions, the higher risk of metastasis [26]. Early wide surgical excision with radical neck dissection remains the mainstay of treatment. Adjuvant radiotherapy and chemotherapy have also been beneficial for treatment. Overall the prognosis of LMS is poor and hence early diagnosis is the key to the management [27]. Because it has a high rate of recurrence and metastasis, long term regular follow up is necessary [28].

Conclusion

This case showed transformation of the atypical leiomyoma to leiomyosarcoma so clinicians should be aware of this occurrence to prevent misdiagnosis although this conclusion will need more study in the future.

Acknowledgement

The authors wish to thank Prof. Farokh Ghavam (pathologist) and Dr. Farhad Nematy for helpful advice and valuable discussion.

Conflict of Interest

There is no conflict of interest to declare.

Reference

- [1] Schenberg ME, Sloop PJ, Koole R. Leiomyosarcoma of the oral cavity. Report of four cases and review of the literature. *J Craniomaxillofac Surg* 1993; 21:342-7.
- [2] Yadav J, Bakshi J, Chouhan M and Modi R. Head and neck leiomyosarcoma. *Indian J Otolaryngol*

- Head Neck Surg 2013; 65: S1-S5.
- [3] Sharma R, et al. Oropharyngealleiomyosarcoma. *Ind J Otolaryngol Head Neck Surg.* 2004; 56(3):230-232.
- [4] Bishwajit M, Fatema S, Sanjay J, Nidhi S, Sonal S, Ankur B. Leiomyosarcoma of mandible: A case report and review of literature. *Int. Journal of Contemporary Dentistry.* 2010; 1:58-63.
- [5] Ethunandan M, Stokes C, Higgins B, Spedding A, Way C and Brennan P. Primary oral leiomyosarcoma: A clinico-pathologic study and analysis of prognostic factors. *Int J Oral Maxillofac Surg* 2007; 36: 409-416.
- [6] Somerhausen N, Fletcher CD. Leiomyosarcoma of soft tissue in children: Clinicopathologic analysis of 20 cases. *Am J Surg Pathol* 1999; 23:755-63.
- [7] Bharambe BM, Deshpande KA, Sanjay G, et al. Malignant Transformation of Leiomyoma of Uterus to Leiomyosarcoma with Metastasis to Ovary *J Obstet Gynaecol India.* 2014 Feb; 64(1): 68-69 doi: 10.1007/s13224-012-0202-4
- [8] Croce A, Moretti A, Laus M, Crescenzi D. Leiomyosarcoma of the base of the tongue and free edge of the epiglottis: A case report. *J Med Case Rep* 2012; 6:400.
- [9] Luaces Rey R, Lorenzo Franço F, Gómez Oliveira G, PatinoSeijas B, Guitian D, Lopez-Cedrun Cembranos JL. Oral leiomyoma in retromolar-trigone. A case report. *Med Oral Patol Oral Cir Bucal* 2007; 12:E53-5.
- [10] Verma M, Lal P. Leiomyosarcoma of tongue: A case report and review of literature *Asian Journal of Oncology/Jul-Dec 2016/Volume 2/Issue 2* 82-84. 10.4103/2454-6798.197376
- [11] Deepak Kumar J Nagpal, Prashant R Prabhu, Amisha Shah, Sangeeta Palaskar Leiomyosarcoma of the buccal mucosa and review of literature *J Oral Maxillofac Pathol.* 2013 Jan-Apr; 17(1): 149. doi: 10.4103/0973-029X.110732
- [12] Yan B, Li Y, Pan J, Xia H and Li LJ. Primary oral leiomyosarcoma: a retrospective clinical analysis of 20 cases. *Oral Dis* 2010; 16: 198-203.
- [13] Leiomyosarcoma of the mandibular canal. Possible differential diagnosis of cystic processes of the mandible]. Ayad W, Dieckmann J, Freitag P, Wierich W *Mund Kiefer Gesichtschir.* 1998 Jan; 2(1):42-3.
- [14] Nikitakis NG, Lopes MA, Bailey JS, Blanchaert RH, Jr, Ord RA, Sauk JJ. Oral leiomyosarcoma: Review of the literature and report of two cases with assessment of the prognostic and diagnostic significance of IHC and molecular markers. *Oral Oncol.* 2002; 38:201-8.
- [15] Allen, C.M., Neville, B., Damm, D.D. and Marsh, W.: Leiomyosarcoma metastatic to the oral region. Report of three cases. *Oral Surg.*, 76, 752-756 (1993).
- [16] Tsounias, B.: Metastatic uterine tumor to the oral cavity: case report and 20-year review of the English literature. *Ann. Dent.*, 47, 26-27 (1988).
- [17] Leiomyosarcomas of the oral cavity: an unusual topographic subset easily mistaken for nonmesenchymal tumours. Dry SM, Jorgensen JL, Fletcher CD *Histopathology.* 2000 Mar; 36(3):210-20.
- [18] Fasanmade AW, Newman L. Primary leiomyosarcoma of oral cavity: a case report and review of literature. *Can J Plast Surg.* 2002; 10:113-6.
- [19] Krishnan V, Miyaji C, Mainous E. Leiomyosarcoma of the mandible: case report. *J Oral Maxillofac Surg* 1991; 49:652-5.
- [20] Leiomyosarcoma of the oral cavity: Report of seven cases and review of literature H. Amarapala a, W.M. Tilakaratne *Oral Oncology EXTRA* (2006) 42, 14-17 doi:10.1016/j.oee.2005.08.001
- [21] Parker WH, Fu YS, Berek JS. Uterine sarcoma in patients operated on for presumed leiomyoma and rapidly growing leiomyoma. *Obstet Gynecol.* 1994; 83:414-8.
- [22] Leiomyosarcoma of the buccal mucosa: a case report with immunohistochemistry findings. Yadav R, Bharathan S *J Oral Sci.* 2008 Jun; 50(2):215-8.
- [23] Hashimoto H, Daimaru Y, Tsuneyoshi M, Enjoji M. Leiomyosarcoma of the external soft tissues. A clinicopathologic, immunohistochemical, and electron microscopic study. *Cancer* 1986; 57:2077-88.
- [24] Ahn JH, Mirza T, Ameerally P. Leiomyosarcoma of the tongue with multiple metastases: A case report and review of literature. *J Oral Maxillofac Surg* 2012; 70:1745-50.
- [25] Enzinger FM, Weiss SW. *Soft Tissue Tumors.* 2nd

ed. New Delhi: BI Publications; 1988. Leiomyosarcoma; pp. 402–21.

- [26] Schutz A, Smeets R, Driemel O, Hakim SG, Kosmehl H, Hanken H and Kolk A. Primary and secondary leiomyosarcoma of the oral and perioral region-clinicopathological and immunohistochemical analysis of a rare entity with a review of the literature. *J Oral Maxillofac Surg* 2013; 71: 1132-1142.
- [27] Willers H, Hug EB, Spiro IJ, Efrid JT, Rosenberg AE, Wang CC. Adult soft tissue sarcomas of the head and neck treated by radiation and surgery or radiation alone: Patterns of failure and prognostic factors. *Int J Radiat Oncol Biol Phys.* 1995; 33:585–93.
- [28] Leiomyosarcoma of the buccal mucosa: a case report with immunohistochemistry findings. Yadav R, Bharathan S *J Oral Sci.* 2008 Jun; 50(2):215-8.

Please cite this paper as:

Fallahi Motlagh M, Janbaz Y, Mirzaei Z; Malignant transformation of leiomyoma of the mandible into leiomyosarcoma: A case report. *J Craniomax Res* 2019; 6(4): 164-170