



Comprehensive Esthetic Evaluation of Maxillary Central Incisor Single-Tooth Implant: Utilizing Visual Analogue Scale and Assessing Alignment with PES/WES Criteria by Dental Specialists

Faezeh Atri ^{1,2}, Mehran Sarabi ³, Mohammad Mahdi Abbasnia Tehrani ⁴, Masoumeh Eftekhari ^{5*} , Nina Rouzmeh ⁶

1. Department of Prosthodontics, School of Dentistry, Tehran University of Medical Sciences, Tehran, Iran.

2. Craniomaxillofacial Research Center, Tehran University of Medical Sciences, Tehran, Iran.

3. Department of Civil Engineering, Science and Research Branch, Islamic Azad University, Tehran, Iran.

4. School of Dentistry, Tehran University of Medical Sciences, Tehran, Iran.

5. Department of Periodontology, Boston University, Henry Goldman School of Dental Medicine, Boston, MA, USA.

6. DDS, MSc, Periodontist and Implantologist, Private Practice, Tehran, Iran.

ARTICLE INFO

Article Type:
Original Article

Received: 17 July 2024

Revised: 10 October 2024

Accepted: 1 December 2024

*Corresponding author:

Masoumeh Eftekhari

Department of Periodontology, Boston University,
Henry Goldman School of Dental Medicine, Boston,
MA, USA.

Tel: +98-21-84903747

Fax: +98-21-84903747

Email: masoumeh@bu.edu

ABSTRACT

Introduction: Single-tooth implants are a common dental treatment, with a growing emphasis on esthetic out-comes due to their high survival and success rates, especially in esthetic areas. This study assessed consensus among specialists using the Visual Analogue Scale (VAS), focusing on the objective criteria of Pink Esthetic Score (PES) and White Esthetic Score (WES).

Materials and Methods: This cross-sectional study evaluated the esthetic aspects of a maxillary central single-tooth implant using VAS, involving 18 prosthodontists, 11 restorative specialists, 12 periodontists, and 11 Oral Maxillofacial Surgeons. A photo of an ideally contoured implant-supported restoration, taken three months post-delivery, underwent alterations to create 15 variations based on PES/WES criteria. Specialists provided VAS scores (0 to 10) for restoration esthetics and soft tissue surrounding the implant. Scores were compared with PES/WES, and Pearson correlation coefficients determined relationships. The significance level of the p-value is 0.05.

Results: Prosthodontists showed a strong correlation with PES (0.86 ± 0.09), WES (0.88 ± 0.07), and PES/WES (0.88 ± 0.08). Restorative specialists exhibited correlations of PES (0.73 ± 0.25), WES (0.73 ± 0.29), and PES/WES (0.74 ± 0.28). Periodontists demonstrated correlations with PES (0.87 ± 0.07), WES (0.84 ± 0.08), and the ratio of PES to WES (0.86 ± 0.07). OMF surgeons had correlations of PES (0.83 ± 0.11), WES (0.85 ± 0.09), and PES/WES (0.85 ± 0.1). Inter-group correlations did not significantly differ (P Value > 0.05).

Conclusion: Robust correlations exist among specialists in evaluating implant esthetics using VAS and PES/WES, with restorative and surgical specialists displaying a stricter approach.

Keywords: White esthetic score; Pink esthetic score; Visual analog scales; Implant-supported single crown.

Please cite this Article as:

Atri F, Sarabi M, Abbasnia Tehrani MM, Eftekhari M, Rouzmeh N. Comprehensive Esthetic Evaluation of Maxillary Central Incisor Single-Tooth Implant: Utilizing Visual Analogue Scale and Assessing Alignment with PES/WES Criteria by Dental Specialists. J Craniomaxillofac Res 2025; 12(1): 37-45. DOI: [10.18502/jcr.v12i1.19671](https://doi.org/10.18502/jcr.v12i1.19671)



Copyright © 2025 Tehran University of Medical Sciences.

This work is licensed under a Creative Commons Attribution-NonCommercial 4.0 International license (<https://creativecommons.org/licenses/by-nc/4.0/>). Non-commercial uses of the work are permitted, provided the original work is properly cited.

Introduction

The face is a symbolic representation of identity, with a smile acting as a revealing glimpse into one's personality. Achieving a harmonious smile involves considering eight essential elements, where the alignment and appearance of teeth significantly contribute to overall facial harmony and symmetry [1,2]. Currently, edentulous patients can effortlessly replace their missing teeth with implants to regain the same functionality as natural teeth [3,4]. Dental implants are considered a standard treatment in modern dentistry. With their impressive survival and success rates, there is a growing emphasis on achieving not just functional but also esthetic excellence, particularly in esthetic regions [5].

Recently, dental implants serve not only to restore functionality for patients but also to ensure aesthetic enhancements. Hence, a comprehensive evaluation of success involves both objective aesthetic assessments and patient-reported treatment outcomes [6]. The aesthetic evaluation can be conducted through both subjective and objective methods. In the subjective approach, the perception of beauty and the surrounding soft tissue is assessed by a clinician or a patient using a pre-designed Visual Analogue Scale (VAS) tool [7,8]. The Visual Analogue Scale (VAS) serves as a psychometric response tool, capturing nuanced subjective perceptions with a continuous line that represents a spectrum of experiences. It proves to be a versatile and effective means for assessing the intensity of subjective responses, particularly in evaluating aesthetic and emotional dimensions [9]. For the assessment of implant esthetics, multiple beauty indices are employed to evaluate the soft tissue around the implant and the implant restoration. These indices, such as the Pink Esthetic Score (PES) and White Esthetic Score (WES), serve as objective measures for evaluating the aesthetic outcomes of implant treatment [10]. It is worth mentioning that PES comprises five parameters:

1. Mesial papilla 2. Distal papilla, 3. Facial mucosal margin, 4. Facial mucosal surface, and 5. Root convexity—evaluating color and surface structure of soft tissue on the facial aspect of the implant. Scores for each parameter range from 0 to 2. The cumulative score, with a maximum of 10, established a clinically acceptable threshold set at 6 [8,11]. WES specifically assesses the visible part of the implant restoration, focusing on the crown that emerges from the surrounding mucosa. This evaluation is based on 5 parameters: 1. Tooth form, 2. Volume and external boundaries of the clinical

cal crown, 3. Tooth color, including Hue and Value, 4. Surface, and 5. Translucency. The maximum achievable score is 10, with a clinically acceptable threshold set at 6. Consequently, the highest attainable composite score for PES/WES is 20 [8,12]. It is noteworthy that numerous studies have utilized the Pink Esthetic Score (PES) and White Esthetic Score (WES) as reliable criteria for aesthetic evaluation across various contexts [14-20]. The Pink Esthetic Score (PES) and White Esthetic Score (WES) are widely accepted indices for assessing the aesthetic outcomes of single implants, while the Visual Analogue Scale (VAS) is recommended for overall satisfaction evaluation. However, consistency between VAS and PES/WES scores may vary due to scorer perception. Thus, combining these scoring systems is crucial for clinicians to achieve a comprehensive evaluation of implant restoration aesthetics [13,21,22].

Given the limited studies that explore the correlation of specialists' opinions with WES and PES, this study was undertaken to evaluate the subjective correlation among specialists in Prosthodontics, Restorative Dentistry, Periodontics, and Oral and Maxillofacial Surgery using VAS. The aim was to compare these subjective assessments with the objective indices of PES and WES. Our study aims to test two null hypotheses: first, whether there is a correlation between specialists' VAS assessments and PES/WES results, and second, whether VAS scores vary among specialists from different dental specialties.

Materials and Methods

For this study, we acquired an initial image of the ideal implant-supported restoration of a right maxillary incisor, captured three months post-delivery. This benchmark image, obtained with permission from cases treated by Professor Dennis Tarnow, is assumed as the standard, boasting the highest PES and WES scores (Figure 1). To ensure a controlled and systemic evaluation, the image underwent modifications using Adobe Photoshop 2020 software, aligning with the 15 specified modes detailed in Table 3 (Figures 2 & 3). Fifteen scenarios, developed based on the PES/WES index, were assessed by a prosthodontist and a periodontist, and their scores were documented. These 15 images were uploaded as an online check-list on the Google Forms platform and shared with prosthodontists, restorative specialists, periodontists, and oral and maxillofacial surgeons through virtual platforms such as WhatsApp (Figure 4). Specialists from the dental school of Tehran University of Medical Sciences were invited to participate, resulting in the involvement of

18 prosthodontists, 11 restorative specialists, 12 periodontists, and 11 oral and maxillofacial surgeons. They were tasked with providing a score from 0 to 10 for each photograph based on the Visual Analogue Scale (VAS) index. Furthermore, they were asked to share their subjective opinions regarding the aesthetics of the restoration and the soft tissue around the implant. Participants were also encouraged to note any specific issues that influenced deduction in the beauty score (with 0 representing the least beautiful and 10 representing the most beautiful).

In the final step, the scores given by prosthodontists, restorative specialists, periodontists, and oral and maxillofacial surgeons, utilizing the VAS, were compared to the assigned PES/WES scores for each photograph. Correlations were obtained separately for the scores of each specialist with the PES/WES, WES, and PES indices. The Pearson Correlation Coefficient was utilized to assess the correlation between each specialist's opinions and the PES/WES, WES, and PES indices. Descriptive one-way ANOVA analysis was employed to calculate the average correlation within each group. Tukey HSD post hoc test was then used to compare the mean correlations between the two groups. Statistical significance was assumed for p -values < 0.05 .

Results

The correlation results obtained in the groups of Prosthodontics, Restorative Dentistry, Periodontics, and Oral and Maxillofacial Surgery with the PES/WES, WES, and PES indices are as follows (Tables 1 & 2). The results indicate a strong correlation between the opinions of specialists in all four groups with all three indices. (Statistically, a correlation above 0.7 is considered strong). The statistical differences in the mean correlation scores of specialist groups with the PES/WES, WES, and PES indices are as follows (Table 3).

Among respondents who provided reasons for their ratings (12 out of 18 in the Prosthodontics group, 8 out of 11 in the Restorative group, 7 out of 12 in the Periodontics group, and 5 out of 11 in the Oral and Maxillofacial Surgery group responded to the open-ended question), Prosthodontists predominantly focused on factors associated with the PES index. The majority directed their attention to the deficiency of the mesial papilla (55.5%) while paying the least attention to the deficiency of the gingival margin (8.86%). In the Restorative group, the highest attention was given to the deficiency of the distal papilla (88%), with the least attention related to the color deficiency of the gingiva (12%). Periodontists showed the highest attention

on the deficiency of the mesial papilla (100%) and the least attention on the color deficiency of the gingiva (31.4%). Within the Oral and Maxillofacial Surgery Group, specialists paid the most attention to factors related to the PES index, specifically the deficiency of the mesial papilla (90.9%), and the least attention to the deficiency of the gingival margin (12.9%). For WES index factors, Prosthodontists devoted the most attention to the deficiency in the color of the implant restoration (78.8%) and showed the least attention to translucency (24.6%).

In the Re-restorative group, the highest attention was given to the deficiency in the form of implant restoration (85.7%), while the lowest attention was towards translucency (19%). Periodontists exhibited the highest focus on form (85.4%) and color of the implant restoration (79.6%), while the least emphasis was on translucency (2.4%). In the Oral and Maxillofacial Surgery Group, specialists paid the most attention to factors related to the WES index, specifically the color mismatch of the implant restoration (80%), and the least attention to the surface structure of the restoration (0%).



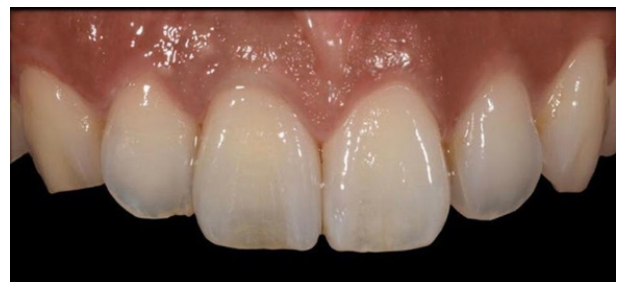

Figure 1. An ideal picture of the Right Maxillary Central Incisor Implant with the highest WES and PES.



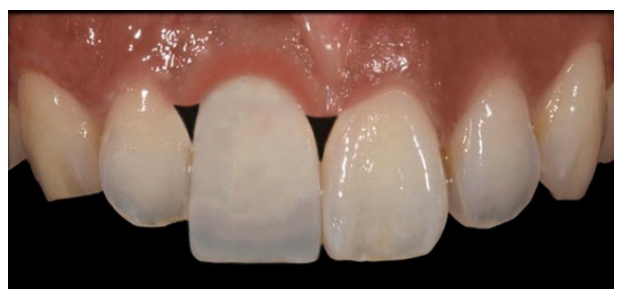

Figure 2. Major modifications have been applied to all PES and WES factors, resulting in a total score of zero for this image (Table 1-Row 1).



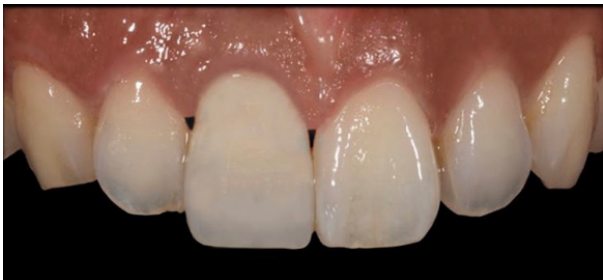

Figure 3. Minor modifications have been made across all PES and WES factors, resulting in a total score of 10 (Table 1- Row 6).

**Implant Treatment Esthetic
Evaluation Questionnaire**

Instructions

- In this questionnaire, you will see photographs of the right maxillary central implant tooth, which has been altered using Photoshop in the veneer and the soft tissue around it. Please evaluate each photograph esthetically and provide a score from 0 (minimum) to 10 (maximum). Additionally, list the defects that contributed to the loss of the esthetic score.

Specialty Information

- Please specify your specialty type:
 - ☐ Dental Prostheses
 - ☐ Periodontics
 - ☐ Restorative and Esthetic Maxillofacial Surgery

Photo Evaluation - Photograph 1

- Esthetic Score: (Select one)
 - 0 ○ 1 ○ 2 ○ 3 ○ 4 ○ 5 ○ 6 ○ 7 ○ 8 ○ 9 ○ 10
- Defects Noted:
 - (Please describe any visible defects that affect the esthetic appearance.)

Figure 4. Part of the prepared online checklist.

Table 1. Pink Esthetic Score sheets as interpreted by Belser [11].

Parameter	Absent	Incomplete	Complete
Mesial papilla	0	1	2
Distal papilla	0	1	2
	Major discrepancy	Minor discrepancy	No discrepancy
Curvature of facial mucosa	0	1	2
Level of facial mucosa	0	1	2
Root convexity/soft tissue color and texture	0	1	2

Table 2. White Esthetic Score sheets as interpreted by Belser [13].

Parameter	Major discrepancy	Minor discrepancy	No discrepancy
Tooth form	0	1	2
Tooth volume/outline	0	1	2
Color (hue/value)	0	1	2
Surface texture	0	1	2
Translucency	0	1	2

Table 3. 15 different modes of altering photographs in Adobe Photograph-shop software.

Photograph	Changes made in PES	Changes made in WES	Total scores PES, WES
1	All items are major	All items are major	0
2	Major: distal papilla, color, lining, gingival curvature harmony. Minor: mesial papilla	Major: volume, form, veneer texture, translucency incisal edge Minor: restoration color	2
3	All items in major (except mesial papilla which remained unchanged)	All items are major (except for the restoration form which remained unchanged)	4
4	Major: Color, lining, gingival margin harmony. Minor: distal papilla	Major: color, volume, restoration form minor: translucency incisal edge	6
5	Major: mesial papilla, color, gingival lining	Major: form, volume of restoration Minor: texture and color of the restoration	8
6	All items are minor	All items are minor	10
7	Major: lining, gingival margin harmony	Major: form, restoration volume	12
8	Major: gingival color Minor: gingival margin harmony	Major: restoration color Minor: Surface texture	14
9	Major: distal papilla	Major: veneer form	16
10	Minor: Gingival color	Minor: Incisal edge translucency	18
11	All items unchanged	All items unchanged	20
12	All items unchanged	Minor: form, restoration volume	18
13	Minor: Gingival lining, distal papilla	All items unchanged	18
14	All items unchanged	Major: restoration color	18
15	Major: mesial papilla	All items unchanged	18

Discussion

In this study, our objective was to evaluate the alignment between specialists' subjective assessment using the Visual Analogue Scale (VAS) and the objective measures of aesthetic evaluation, specifically the Pink Esthetic Score (PES) and White Esthetic Score (WES). Notably, our findings demonstrated a significant level of consensus among participants, with the vast majority exhibiting consistent opinions when employing the VAS for aesthetic assessment. This outcome supports our null hypothesis, confirming a correlation between specialists' subjective assessments using VAS and PES/WES results. While most studies in implant treatment esthetics have focused on comparing patient-rated VAS scores with PES/WES indices, our study uniquely evaluated the correlation between the perceptions of specialists in Prosthodontics, Restorative Dentistry, Periodontics, and Oral and Maxillofacial Surgery based on VAS and PES/WES scores. Kristian Kniha et al. conducted a comprehensive assessment of the esthetic evaluation of maxillary single-tooth implants using PES, WES, and the Peri-implant Crown Index

(PICI), involving various dental specialists. Orthodontists reported significantly lower scores compared to other groups, while patient satisfaction remained notably high [23]. Several studies, including those by Cho et al., have demonstrated a strong connection between patients' assessments using the Visual Analogue Scale (VAS) and objective indices, such as PES/WES, evaluated by dentists [24]. Additionally, Ruchika Rupchandani et al. found a significant correlation between PES/WES scores and VAS assessments [25]. Moreover, Gjelvod et al., in their randomized clinical trial comparing immediate and delayed loading single-tooth implants, utilized WES and PES over a 5-year follow-up period, revealing no statistically significant differences between the two loading techniques [26]. However, other studies, including those by Belser et al., Altay et al., Angkaew et al., Boon et al., and Adam R. Jones et al., found no significant correlation between PES/WES and patient-rated VAS [6,11,27-29]. Additionally, Khairredine Hamadane et al. observed a weak correlation between the perception of non-expert subjects and aesthetic indices. Furthermore, Chu-Nan Zhang et al. assessed the esthetic outcomes of different

zirconia implant restorations and found discrepancies between professional and patient evaluations [30,31]. Xiao-Lin Deng et al. and Alethea Li Foong et al. conducted studies evaluating various aspects of esthetic outcomes in dental restorations, highlighting significant differences in perception between clinicians and patients [32,33]. Moreover, L. Chen et al. compared conventional and socket shield techniques (SST) for immediate implant restorations, revealing variances in PES and WES scores among different groups. Similarly, Adrien Pollini et al. assessed single implant restoration esthetics among different dental professionals and laypeople, finding color to be the most crucial parameter affecting esthetic outcomes [34,35].

In a singular study undertaken by Hartlev and colleagues involving 54 implants, they not only scrutinized patients' perspectives on the aesthetic aspects of implant restorations and the adjacent soft tissue using the VAS tool, comparing with scores derived from PES/WES index but also delved clinicians' viewpoints regarding implant aesthetics and surrounding soft tissue, utilizing the VAS tool. The study showcased a robust correlation between the VAS scores assigned by specialists in surgery, periodontics, and prosthodontics and the corresponding PES/WES scores they allocated [7]. In the current study, the perceptions of specialists in prosthodontics, restorative dentistry, and maxillofacial surgery were assessed using the VAS tool. The results revealed a correlation between the specialists' opinions based on the VAS tool and the outcomes derived from the PES/WES index, aligning with the findings of the Hartlev study [7].

Many studies have been conducted to examine the type of specialization in assessing the esthetic aspects of implant restoration and the surrounding soft tissue using the PES/WES index. Cho and colleagues, as well as Tettemanti et al., stated that there is no significant difference in the PES/WES scoring among different specialist groups [10,27]. Al-Dosari et al., who examined the opinions of periodontists, orthodontists, and oral surgeons, concluded that there was a significant difference in PES/WES and WES scoring among different specialties. In their study, oral surgeons gave the highest, while prosthodontists gave the lowest PES/WES scores. Periodontists, after oral surgeons, are considered to have the highest PES/WES scores [36]. None of the reviewed studies assessed the perception of restorative specialists regarding the aesthetics of implant restorations and the surrounding soft tissue. In our study, the perception of prosthodontists, restorative specialists, periodontists, and oral and maxillo-

facial surgeons regarding the beauty of implants and the surrounding soft tissue, as measured by the VAS tool, did not show a significant difference in correlation with the PES/WES index. However, restorative specialists and oral surgeons were stricter in their scoring, and their correlation with the PES/WES index was lower compared to periodontists and prosthodontists (Restorative Specialists < Oral Surgeons < Periodontists < Prosthodontists).

In the present study, regarding the soft tissue around the implant, the deficiency of the mesial papilla and distal papilla garnered more attention from specialists in all four groups. The least attention, from the perspective of specialists, was allocated in the prosthodontics group to the facial mucosal margin, in the restorative specialists' group to color and surface structure, in the periodontics group to the mucosal color, and in the maxillofacial surgery group to the lack of harmony in the facial mucosal margin. Based on these studies, the significant factor of gingival color was notably overlooked by specialists. While changes in gingival color can indicate inflammation and, beyond its impact on the aesthetics of implant treatment results, it holds substantial importance in evaluating the health of the surrounding soft tissue, demanding more attention and precision in assessment [37]. In the Cho study, the lowest scores were assigned to the mesial and distal papillae. They stated that most examined samples in their study had lost their teeth due to periodontal disease, which could be a significant influencing factor in the development of papillae in the interdental space [27].

However, this issue indicates that interdental papillae play a significant and crucial role in beauty assessment and scoring by specialists. It appears that the patient's perception of the beauty of implant restoration and the surrounding soft tissue is not significantly influenced by the position of the papillae [7]. Hartlev et al. demonstrated in their study that in 2/3 of the samples, the inter-implant papillae and adjacent teeth were imperfect. However, patients expressed very high satisfaction with their implant treatment, the beauty of the implant restoration, and its surrounding soft tissue [7]. In the evaluation of implant restorations by specialists from all four groups, existing flaws in the form and color of the restorations garnered the highest attention, while, according to the prosthodontists, restorative specialists, and periodontists, the translucency of the incisal edge of the restoration received the least importance. Interestingly, none of the oral surgeons found the surface texture of the restoration to be noteworthy. The analysis of these studies revealed

that translucency and surface structure of implant restorations are aspects that have not received much attention from specialists. However, in the present study, maxillofacial surgeons and prosthodontists showed the highest emphasis on the color of implant restorations based on the WES criteria. Considering that shade mismatch is the second most common reason for redoing restorations, this underscores the importance of color harmony [38].

Restorative and periodontics specialists paid more attention to the form of teeth. Since the perception of the size and contours of objects falls on the cone receptors in the human retina, which include the highest number of receptors, any inconsistency in the form and contour of restorations attracts significant attention. Thus, ensuring harmony in the form and contour of restorations, similar to natural teeth, is crucial [39]. The least attention among specialists was devoted to surface structure and translucency, as the perception of these two elements is the responsibility of cone cells in the eyes, which are fewer in number and require meticulous attention to detail. Translucency and surface texture, although challenging to replicate accurately in dental laboratories, can make the restoration appear vital and indistinguishable from natural teeth when closely matched to the patient's natural dentition [39].

Conclusion

PRP leads to reduction of complications after surgery. In the present study, a strong correlation was demonstrated among the opinions of prosthodontists, restorative specialists, periodontists, and maxillofacial surgeons regarding the evaluation of the aesthetic aspects of implant restorations and the surrounding soft tissue. This correlation was assessed based on the VAS tool and compared with the PES/WES index. However, specialists in restorative dentistry and surgery tended to be stricter in their scoring. Among the soft tissue components, papillary deficiency attracted the most attention, while color and the curvature of the facial mucosa received the least focus from specialists. The color and form of the restoration, among factors related to the beauty of implant restorations, garnered more attention than other elements, with less emphasis on structure and translucency.

Conflict of Interest

There is no conflict of interest to declare.

References

- [1] Gbadebo OS, Lawal FB, Sulaiman AO, Ajayi DM. Dental implant as an option for tooth replacement: The awareness of patients at a tertiary hospital in a developing country. *Contemporary clinical dentistry*. 2014; 5(3):302.
- [2] Sabri R. The eight components of a balanced smile. *J Clin Orthod*. 2005; 39(3):155-67.
- [3] Albrektsson T, Zarb G, Worthington P, Eriksson A. The long-term efficacy of currently used dental implants: a review and proposed criteria of success. *Int j oral maxillofac implants*. 1986; 1(1):11-25.
- [4] Wang, II, Barootchi S, Tavelli L, Wang HL. The peri-implant phenotype and implant esthetic complications. Contemporary overview. *J Esthet Restor Dent*. 2021; 33(1):212-23.
- [5] Fürhauser R, Florescu D, Benesch T, Haas R, Mailath G, Watzek G. Evaluation of soft tissue around single-tooth implant crowns: the pink esthetic score. *Clinical oral implants research*. 2005; 16(6):639-44.
- [6] Altay MA, Sindel A, Tezerişener HA, Yıldırım N, Özarslan MM. Esthetic evaluation of implant-supported single crowns: a comparison of objective and patient-reported outcomes. *International journal of implant dentistry*. 2019; 5(1):2-.
- [7] Hartlev J, Kohberg P, Ahlmann S, Andersen NT, Schou S, Isidor F. Patient satisfaction and esthetic outcome after immediate placement and provisionalization of single-tooth implants involving a definitive individual abutment. *Clinical oral implants research*. 2014; 25(11):1245-50.
- [8] Hof M, Umar N, Budas N, Seemann R, Pommer B, Zechner W. Evaluation of implant esthetics using eight objective indices—Comparative analysis of reliability and validity. *Clinical oral implants research*. 2018; 29(7):697-706.
- [9] Chander NG. Visual analog scale in prosthodontics. *The Journal of Indian Prosthodontic Society*. 2019; 19(2):99.
- [10] Tettamanti S, Millen C, Gavric J, Buser D, Belser U, Brägger U, et al. Esthetic Evaluation of Implant Crowns and Peri-Implant Soft Tissue in the Anterior Maxilla: Comparison and Reproducibility of Three Different Indices. *Clinical Implant Dentist-*

- ry and Related Research. 2015; 18.
- [11] Sanchez-Perez A, Nicolas-Silvente AI, Sanchez-Matas C, Molina-García S, Navarro-Cuellar C, Romanos GE. Primary stability and PES/WES evaluation for immediate implants in the aesthetic zone: a pilot clinical double-blind randomized study. *Scientific Reports*. 2021; 11(1):20024.
- [12] Belser UC, Grütter L, Vailati F, Bornstein MM, Weber HP, Buser D. Outcome evaluation of early placed maxillary anterior single-tooth implants using objective esthetic criteria: a cross-sectional, retrospective study in 45 patients with a 2-to 4-year follow-up using pink and white esthetic scores. *Journal of periodontology*. 2009; 80(1):140-51.
- [13] Afrashtehfar KI, Assery MKA, Bryant SR. Aesthetic Parameters and Patient-Perspective Assessment Tools for Maxillary Anterior Single Implants. *Int J Dent*. 2021; 2021:6684028.
- [14] Godani A, Iyer J, Nadgere J, Mohite A, Gaikwad A. Impact of immediate interim restoration on peri-implant tissues around immediately placed single dental implants in the esthetic region: A systematic review and meta-analysis. *J Prosthet Dent*. 2024.
- [15] Amorfini L, Pesce P, Migliorati M, Drago S, Storelli S, Romeo E, et al. Implant rehabilitation of the esthetic area: A five-year retrospective study comparing conventional and fully guided surgery. *Clin Implant Dent Relat Res*. 2023; 25(3):438-46.
- [16] Lyu XL, Shi JY, Qian SJ, Lai HC. [Short-term comparison of the clinical efficacy of angulated screw-retained implant crowns and cemented implant crowns in esthetics region]. *Shanghai Kou Qiang Yi Xue*. 2022; 31:423-8.
- [17] Padhye NM, Calciolari E, Zuercher AN, Tagliaferri S, Donos N. Survival and success of zirconia compared with titanium implants: a systematic review and meta-analysis. *Clin Oral Investig*. 2023; 27(11):6279-90.
- [18] Genetti L, Ercoli C, Kotsailidi EA, Feng C, Tsigarida A, Russo LL, et al. Clinical Evaluation of Pink Esthetic Score of Immediately Impressed Posterior Dental Implants. *J Prosthodont*. 2022; 31(6):496-501.
- [19] Han X, Qi C, Guo P, Zhang S, Xu Y, Lv G, et al. Whole-Process Digitalization-Assisted Immediate Implant Placement and Immediate Restoration in the Aesthetic Zone: A Prospective Study. *Med Sci Monit*. 2021; 27:e931544.
- [20] Merchant A, Maiti S, Rajaraman V, Velayudhan A, Ganapathy DM. Comparative analysis of pink and white esthetics of anterior full veneer crown: Indian scenario. *J Adv Pharm Technol Res*. 2022; 13 (Suppl 1):S282-S7.
- [21] Chen Z, Zhang S, Zhou J, Liang H. Immediate versus Delayed Implantation for Single-Tooth Restoration of Maxillary Anterior Teeth: A Comparative Analysis on Efficacy. *Comput Math Methods Med*. 2022; 2022: 4490335.
- [22] Yang JW, Jia PY, Qiu LX, Lu C, Jiang T. [Feasibility analysis of visual analogue scale in esthetic evaluation of anterior implant-supported single crown in maxilla]. *Zhonghua Kou Qiang Yi Xue Za Zhi*. 2021; 56(4):324-8.
- [23] Kniha K, Kniha H, Grunert I, Edelhoff D, Holzle F, Modabber A. Esthetic Evaluation of Maxillary Single-Tooth Zirconia Implants in the Esthetic Zone. *Int J Periodontics Restorative Dent*. 2019; 39(5):e195-e201.
- [24] Cho HL, Lee JK, Um HS, Chang BS. Esthetic evaluation of maxillary single-tooth implants in the esthetic zone. *J Periodontal Implant Sci*. 2010; 40(4):188-93.
- [25] Rupchandani R. Do immediately placed implants have better outcomes when placed with a minimal split-thickness envelope flap? *Evid Based Dent*. 2021; 22(4):126-7.
- [26] Gjølvd B, Kisch J, Chrcanovic BR. A Randomized Clinical Trial Comparing Immediate Loading and Delayed Loading of Single-Tooth Implants: 5-Year Results. *J Clin Med*. 2021; 10(5).
- [27] Cho HL, Lee JK, Um HS, Chang BS. Esthetic evaluation of maxillary single-tooth implants in the esthetic zone. *Journal of periodontal & implant science*. 2010; 40(4):188.
- [28] Jones AR, Martin W. Comparing pink and white esthetic scores to layperson perception in the single-tooth implant patient. *Int J Oral Maxillofac Implants*. 2014; 29(6):1348-53.
- [29] Boon L, De Mars G, Favril C, Duyck J, Quirynen M, Vandamme K. Esthetic evaluation of single implant restorations, adjacent single implant restorations, and implant-supported fixed partial

dentures: A 1-year prospective study. *Clin Implant Dent Relat Res.* 2020; 22(1):128-37.

- [30] Zhang CN, Zhu Y, Zhang YJ, Jiang YH. Clinical esthetic comparison between monolithic high-translucency multilayer zirconia and traditional veneered zirconia for single implant restoration in maxillary esthetic areas: Prosthetic and patient-centered outcomes. *J Dent Sci.* 2022; 17(3):1151-9.
- [31] Hamdane K, Nasri W. Esthetic evaluation of single implant-supported prostheses: Comparative analysis of the reliability of the esthetic indices. *J Esthet Restor Dent.* 2022; 34(4):680-8.
- [32] Foong ALY, Tey VHS, Tan KBC, Teoh KH, Tan K. Esthetic Evaluation of Anterior Implant-Supported Single Crowns: A Comparison Between Patients and Dentists. *Int J Prosthodont.* 2022; 35(4):396-404.
- [33] Deng XL, Yuan S, Zhu DT, Shi L. [Evaluation of red and white aesthetic effects of porcelain veneers in the restoration of developmental anterior dental gaps]. *Shanghai Kou Qiang Yi Xue.* 2023; 32(3):276-9.
- [34] Pollini A, Morton D, Arunyanak SP, Harris BT, Lin WS. Evaluation of esthetic parameters related to a single implant restoration by laypeople and dentists. *J Prosthet Dent.* 2020; 124(1):94-9.
- [35] Chen L, Li DL, Yang Y, Liu XQ, Tan JG. [Esthetic evaluation of conventional and socket shield technique immediate implant restoration]. *Zhonghua Kou Qiang Yi Xue Za Zhi.* 2022; 57(4):346-51.
- [36] Al-Dosari A, Ra'ed Al-Rowis FM, Alshehri F, Ballo AM. Esthetic outcome for maxillary anterior single implants assessed by different dental specialists. *The journal of advanced prosthodontics.* 2016; 8(5):345.
- [37] Balasubramaniam AS, Raja SV, Thomas LJ. Peri-implant esthetics assessment and management. *Dental research journal.* 2013; 10(1):7-14.
- [38] Sikri VK. Color: Implications in dentistry. *Journal of conservative dentistry: JCD.* 2010; 13(4):249-55.
- [39] CJ Kazilek KC. "Rods and Cones of the Human eye". ASU - Ask A Biologist 2010.