

Tehran University of Medical Sciences Publication http://tums.ac.ir

Iran J Parasitol

Open access Journal at http://ijpa.tums.ac.ir



Iranian Society of Parasitology http://isp.tums.ac.ir

Case Report

Disseminated Leishmaniasis Due to Using Immunosuppression Drugs: A Case Report

Maryam AFSHOON ¹, Mohammadreza ABDOLSALEHI ², Golnaz ALINIA ¹, Katayoun BORHANI ², Bahareh YAGHMAIE ¹, *Mahmoud KHODABANDEH ¹

- 1. Pediatric's Center of Excellence, Children's Medical Center, Tehran University of Medical Sciences, Tehran, Iran
- 2. Department of Infectious Diseases, Pediatric's Center of Excellence, Children's Medical Center, Tehran University of Medical Sciences, Tehran, Iran

Received 08 Aug 2019 Accepted 09 Oct 2019

Keywords:

Visceral leishmaniasis; Splenomegaly; Pancytopenia; Iran

*Correspondence Email:

khodabandeh@farabi.tums.ac.ir

Abstract

Visceral leishmaniasis is a common parasitic disease between humans and animals, transmitted by sandflies (Phlebotomus) in the Mediterranean countries, including Iran. The statistics have been reported less than real due to errors in the diagnosis and reporting of affected cases. In this report, we will present the symptoms and manifestations of this disease to reduce late detection and exacerbating factors. The patient was a three-year-old girl from Tehran, Iran who had ascites and hepatomegaly. When she was 9 month-old, she was diagnosed as autoimmune hepatitis after liver biopsy and she was treated with immunosuppressive drugs (Azathioprine, prednisolone, and cyclosporine) for 22 months, but later she suffered from fever, pancytopenia, and hepatosplenomegaly. Then a bone marrow biopsy was done for her. There was a large amount of Leishman body in her bone marrow and treatment for Kala-azar was started for her. In patients with prolonged fever and splenomegaly, especially association with pancytopenia, consider leishmaniasis. Immunosuppressive drugs can disseminate parasitic diseases, including visceral leishmaniasis.

Introduction

eishmaniasis is a common disease between humans and animals transmitted by the protozoa (*Leishmania*). The intracellular type of Leishmania is called

amastigote and its extracellular type is called promastigote. It is transmitted by sandflies (*Phlebotomus*) and it limited to the skin, mucus, or visceral lesions (1). Clinical symptoms of

visceral leishmaniasis are often confusing because their symptoms are different and it associated with hematologic disorders (2).

The incubation period varies from weeks to months, and symptoms include prolonged and low-grade fever, irregular pattern of fever, weight loss, hepatomegaly and splenomegaly, and pancytopenia. The disease begins with fever and agitation and it continues with weight loss and splenomegaly and hepatomegaly, and finally will lead to death in 2-3 years. The cause of death is usually secondary infections and internal bleeding (3). Decreased platelets in patients sometimes cause gastrointestinal bleeding (4). Liver biopsy, spleen biopsy, or bone marrow aspiration are the golden diagnostic methods of kala-azar (5). Visceral leishmaniasis has been reported occasionally in all of 31 provinces of Iran.

However, this disease is endemic in some parts of the country such as northwestern and southern areas with an annual rate of 300 new cases (6). If the disease is not diagnosed for treatment, it may lead to deaths up to 98% of cases, especially in children (1).

Case Report

The patient was admitted to Children's Medical Center of Tehran in 2019 due to ill health with an undiagnosed condition. All the biopsy samples and other clinical investigations performed were part of routine clinical investiga-

tive procedures to determine the nature of the illness.

This report does not contain any identifiable information that could be used to compromise patient confidentiality. Informed consent was taken from the parents before the study.

The patient was a three-yr-old girl who at 9 months of age, one week after traveling to Meshkin-Shahr district in north of Ardabil Province, Northwest of Iran, had a high fever in nights (39-40 °C) and with restlessness. She was referred to the local hospital and conservative treatment was done for her, then she was discharged. Four weeks later, she returned to the hospital with fever. On examination, several macular lesions were seen in the forearm, and in lab tests, hepatic enzymes were raised. In examination and ultrasonography, she had ascites and hepatosplenomegaly. The ascites fluid was tapped and analyzed, which was normal. Due to continuing fever, the patient became a liver biopsy. Liver biopsy was reported autoimmune hepatitis grade 1 and stage 1. She was treated with Azathioprine and prednisolone tablets. Three months later, hepatic enzymes were normal and corticosteroid was tapered. Due to increased liver enzymes, cyclosporine was begun for her.

Several months later, the patient referred with Fever Unknown Origin (FUO), additional lab testing was performed for her. All of the lab tests were normal but three weeks later, in her lab test, pancytopenia occurred (Table 1).

ide to ill lieurill	were normal but three weeks later, in her lab tes
All the biopsy	were normal but times weeks fater, in her fab tes
7 th the blopsy	pancytopenia occurred (Table 1).
estigations per-	parie, coperna occurred (Table 1).
0 1	
nical investiga-	

Laboratory Tests Blood test WBC HB PLT **ESR** CRP ALT ALB Protein **PBS** AST ALK-P BS Cr Na 7.8 85 75 499 1.7 6.5 1990 54000 63 26 77 0.4 131 Normal Urine Analysis SG PΗ Pro Nitrite WBC Leukocyte esterase RBC 1013 6 Positive Positive 8 - 10 10-15 Positive

Table 1: Laboratory findings of the patient

Marrow biopsy was done for her, and many Leishman bodies were seen in her marrow biopsy (Fig. 1). The patient was treated with amphotericin liposomal in days 1, 2, 3, 4, 5, 14, and 21. After that, the fever was discontinued and pancytopenia improved and spleen size decreased.

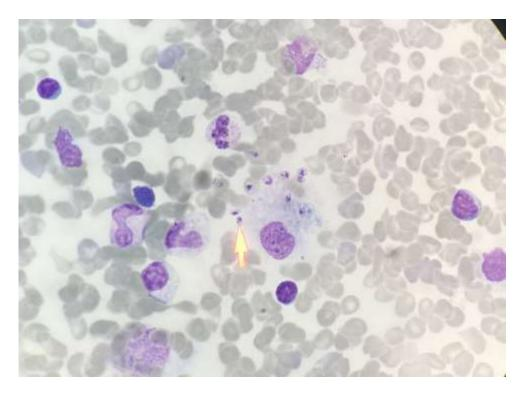

Fig. 1: Giemsa-stained bone marrow smear prepared from patient's bone marrow. The arrow indicates one of Lishman bodies (Original picture)

Discussion

The current study reported a case presented with high fevers at nights, restlessness, ascites and hepatomegaly which was later diagnosed as Kala-azar leishmaniasis. In a study in Mexico, a 5-year-old girl with a 4-month history of fatigue and a 39 °C intermittent fever and a 7 kg weight loss with enlargement of the spleen, kala-azar was diagnosed (7). Therefore, the symptoms are important for diagnosis.

In a study in Iran, on 217 hospitalized patients with DAT positive, sign and symptom were paleness, splenomegaly, fever, hepatomegaly, and lymphadenopathy (8). In our study, the patient had fever and hepatosplenomegaly and pancytopenia.

In France, a two-year-old male with fever and splenomegaly was evaluated, the result of his bone marrow biopsy, spleen, and specific serology was negative, but after three months, his biopsy of bone marrow and specific Leishmaniasis serology was positive (9). In France, the relation between ALL and visceral leishmaniasis was studied. Visceral leishmaniasis can be considered as a rare and opportunistic infection in ALL (10). Immunosuppressive drugs and Immunodeficiency can disseminate leishmaniasis.

Another case report in Italy was presented to the child with symptoms and abnormal blood test results, suspected to ALL. His final diagnosis was leishmaniasis and successfully was treated (11). This report considers visceral leishmaniasis to be a differential diagnosis of ALL children, especially in children who live or travel in the endemic areas.

In India, common symptoms of leishmaniasis include fever, hepatosplenomegaly, anemia, leukopenia, thrombocytopenia, pancytopenia, histiocytosis, and DIC, especially in endemic areas (12). Pancytopenia and hepatosplenomegaly were prominent in the patient in our study and she had a history of traveling to endemic areas.

In Iran, from 516 kala-azar cases: 50.6% of patients were from Meshkin-Shahr and Moghan (13). Our patient had a travel history to Meshkin-Shahr.

Visceral leishmaniasis can be neglected due to the commonality of symptoms with some hematologic diseases such as ALL, as well as some diseases, including immunodeficiency and the use of immunosuppressive drugs such as corticosteroid exacerbation of leishmaniasis. Especially if there is a history of travel to endemic areas.

If there are common symptoms with underlying illness, leishmaniasis may be detected late, and even death, especially in children. This parasite sometimes cannot be detected in the early stages of the disease in tissue sampling, but if there is a strong clinical suspicion, it is recommended to repeat the tests. Therefore, it is important to get a history of the long fever, splenomegaly, pancytopenia, and travel to endemic areas.

Conclusion

In patients with prolonged fever and splenomegaly, especially association with pancytopenia, must be considered leishmaniasis as an important differential diagnosis. Therefore, it is important to ask about the history of travel to endemic areas, history of medication and underlying disease

Acknowledgements

This work was supported by the Faculty of Medicine, Tehran University of Medical Sciences. The funders had no role in study design, data collection and analysis, decision to publish, or preparation of the manuscript.

Conflict of interest

The authors declare that there is no conflict of interest.

References

- 1. Goldman B, Ausiello DA. CECLIL Textbook of Medicine. 25th ed. Philadelphia: USA; 2016.
- 2. Chouchene S, Braham N, A Bouatay et al. [Hematologic abnormalities in infantile visceral leishmaniasis]. Arch Pediator.2015; (11): 1107-11. [Article in French]
- 3. Hashemi S, HaghAzali M. Visceral Leishmaniosis that presented with fever and bloody diarrhea "a case report". RJMS. 2003; 10 (33):151-157.
- 4. Mahmoud Khodabandeh, Ali Rostami, Katayoun Borhani, et al. Treatment of resistant visceral leishmaniasis with interferon gamma in combination with liposomal amphotericin B and allopurinol. Parasitol Int. 2019; 72:101934.
- Fakhar M, Ahmadpour E. An Overview of the Laboratory Diagnostic Procedures of Visceral Leishmaniasis (Kala-Azar). MLJ. 2013; 7 (1): 45-54.
- 6. Sarkari B, Rezaei Z, Mohebali M. Immunodiagnosis of Visceral Leishmaniasis: Current Status and Challenges: A Review Article. Iran J Parasitol. 2018; 13 (3): 331-341.
- 7. Cruz-López O1, Tamariz-Cruz O, Gándara-Ramírez JL, et al. A case of visceral leishmaniasis. Rev Linvest Clin.1997; 49 (3): 231-5.
- 8. Mohebali M. Visceral leishmaniasis in Iran: Review of the Epidemiological and Clinical Feature. Iran J Parasitol: 2013; 8 (3): p.348-358.
- 9. A Nadrid, H Pousse, Laradi-Chebil, et al. [Infantile visceral leishmaniasis: difficult diagnosis in cases complicated by hemophagocytosis]. Arch Pediatr. 1996; 3(9): 881-883. [Article in French]
- Nafil H, Tazi I, Mahmal L. Association of Acute Lymphoblastic Leucomia and Visceral Leishmaniasis. An Biol Clin (Paris). 2011; 69 (6): 729-31.
- 11. Lorusso V, Dantas-Torres F, Caprio F, et al. Pediatric Visceral Leishmaniasis in Itali: A'one Health's Approach is Needed. Parasites & Vectors . 2013; 6: 123.
- 12. Varma N, Naseem S. Hematologic changes in visceral leishmaniasis / kala-azar. Indian J Hematol Blood Transfus. 2010; 26 (3): 78-82.
- 13. Mohebali M, Edrissian Gh H, Nadim A, et al. Application of direct agglutination test (DAT) for the diagnosis and seroepidemiological studies of visceral leishmaniasis in Iran. Iran J Parasitol. 2006; 1: 15- 25.