

Tehran University of Medical Sciences Publication http://tums.ac.ir

## **Iran J Parasitol**

Open access Journal at http://ijpa.tums.ac.ir



Iranian Society of Parasitology http://isp.tums.ac.ir

## **Case Report**

# Gluteal Hydatid Cyst: A Case Report

# Mirsalim SEYEDSADEGHI<sup>1</sup>, Jaffar GHOBADI<sup>2</sup>, Negin HAGHSHENAS<sup>3</sup>, \*Afshin HABIBZADEH<sup>4</sup>

- 1. Department of Surgery, School of Medicine, Ardabil University of Medical Sciences, Ardabil, Iran
- 2. Department of Emergency Medicine, School of Medicine, Ardabil University of Medical Sciences, Ardabil, Iran
- 3. Department of Anesthesiology, School of Medicine, Ardabil University of Medical Sciences, Ardabil, Iran
- 4. Department of Internal Medicine, School of Medicine, Ardabil University of Medical Sciences, Ardabil, Iran

differential diagnosis of any cystic mass.

Hydatid cyst caused by *Echinococcus granulosus* usually involves lung and liver but can appear in other organs. We report a 29-yr-old woman presented to Fatemi Hospital, Ardabil, Iran in 2017 with progressive painful swelling of

the left gluteus which in imaging showed hydatid cyst. The cyst was success-

fully en blocked and the patient was discharged on albendazole treatment

with no recurrence in the symptoms during the first week, first and second

months after surgery follow-up and in the final visit at third months. In the endemic regions, the possibility of hydatid cysts should be considered in

Abstract

Received 10 May 2018 Accepted 22 Aug 2018

*Keywords:* Gluteal; Hydatid cyst; Iran

\*Correspondence Email: afshin.habibzadeh@gmail.com

# Introduction

*chinococcus granulosus* is a parasitic tapeworm responsible for hydatid cyst. Its primary hosts are dogs, sheep and cattle with humans as coincidental intermediate host (1-3). Hydatid cyst is more frequent in Africa, Europe, the Middle East, and Central and South America, Australia and Russia (2,4).

In Iran this disease is endemic, especially in northwestern region (1).

Hydatid cyst mostly involves liver and lungs, but it can appear anywhere in the body (1-5). It can have variable manifestations regarding its size and the organ involved (4,5). There are few reports regarding hydatid cyst in gluteal region (2-5). We report a case of gluteal hydatid cyst in 29-yr-old woman presented as chronic gluteal pain.

### **Case presentation**

A 29-yr-old woman, married, presented to Fatemi Hospital, Ardabil, Iran in 2017 with the complaint of left gluteal pain for a month following corticosteroid injection in that area. The pain was more severe in the week prior to visit caused progressive left limb lame. The patient had no history of medical disease. In physical examination, there was a swelling in the upper lateral quadrant of the left gluteal with no erythema, tenderness or warmness. Neurologic and other examinations were normal.

Ultrasonography (US) of abdomen and chest x-ray were also normal. The US of the left gluteal showed 97\*90\*48 mm cystic lesion in the upper lateral quadrant with 220 cc volume with multiple septations indicative of daughter cysts. Computed tomography of pelvic showed similar findings with size of 108\*76\*48 mm (Fig. 1). Magnetic resonance imaging of the pelvic area also showed cystic lesion with multiple internal loculations in left deep gluteal muscle by 120\*92\*60 mm in dimensions suggestive for hydatid cyst (Fig. 2a, b). Moreover, unilocular cyst with 78\*54\*52 mm dimensions is seen in segment VII and VII liver with subcapsular extension. Other organs were otherwise normal.

Due to the intense and persistent gluteal pain, the patients were subjected to surgical cystectomy. Albendazole 400 mg twice daily were administered a week prior to surgery. Under general anesthesia, en block surgical excision of the mass was performed with care without perforating the cyst wall (Fig. 3 a,b,c). Post-operative period was uneventful. The patient was discharged after 4 days on albendazole 400 mg twice daily for three months course. The patients were free of symptoms with no recurrence during the first week, first and second months after surgery follow-up and in the final visit at third months.

Written informed consent for patient information and images to be published was provided by the patient.

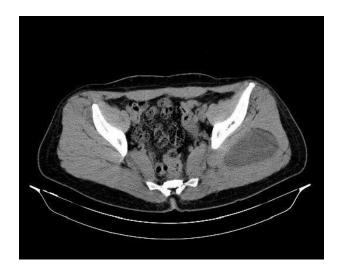

Fig. 1: CT scan demonstrated cystic lesion in the left gluteus

### Discussion

Hydatid cyst can appear in different organs, mostly lung and liver, but it is also reported in other areas, even in rare cases such as uterus (1) and gluteal muscle (3-5). Hydatid cyst can present with different symptoms regarding the size and site involved (1-3). Musculoskeletal hydatid cyst including gluteal cyst is very rare, and usually present with chronic painful mass in that area and usually, patients have previous history of hydatid cyst (5,6). It also may present concomitantly with hydatid cyst in other organs or be a sole presentation. In our case, the patient had painful mass in the gluteal muscle and in imaging we found hydatid cyst in the liver, as well. Therefore, in the endemic regions such as northwest of Iran, hydatid cyst should be considered as the possible differential diagnosis of any painful mass.

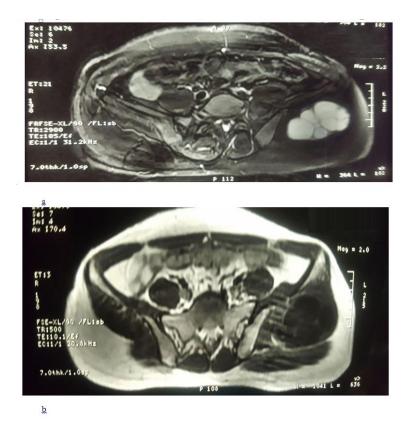

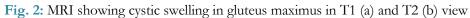

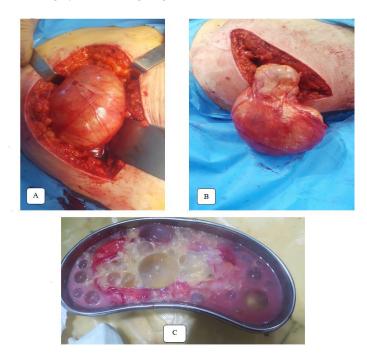

Fig. 3: Preoperative gluteal hydatid cyst (a & b) and postoperative specimen including daughter cysts after cyst was opened

Hydatid cyst is usually diagnosed by history, physical examination, imaging findings and serological tests (2,4,5). In these patients, usually there is a history of animal contact (especially dogs) and living in a sheep-raising or cattle-raising rural area (7). US, CT scan and MRI are modalities that can show the cyst characteristics as well as involvement of the adjacent tissues, while in muscles MRI is more sensitive, especially evaluating the depth of the mass (3,8). All three modalities were used in our patient, and all had shown characteristics of hydatid cyst in the gluteal muscle. MRI also showed involvement of the liver in our patient.

Total surgical excision without opening the cyst is the best option for treatment of symptomatic and painful hydatid cysts, especially if the size is more than 5 cm (8,9). Medical treatment with antihelminithic drugs, such as mebendazole and albendazole, preoperatively and postoperatively should be considered besides surgery to reduce risk for local recurrence (8,10). Our patient received albendazole prior to surgery and for three months after surgery. The cyst was successfully excised with no rupture and complications.

The hydatid cyst in muscles is rare with incidence of 0.5% to 5.4% in the literature (11). However, involvement of gluteal muscle is much rare that reported in few studies (2-5,7,12-14). There are three other studies from Iran reporting the gluteal hydatid cyst including three cases from Ahvaz (15), one case from Tehran (5) and one case from Isfahan presenting as Perianal abscess (16). In all these reports, the cyst was successfully managed with surgery with no complications.

#### Conclusion

Although lung and liver are the common regions for hydatid cyst, it should be considered in any patient with growing mass in any organ especially in endemic areas.

#### **Conflict of interest**

The authors declare that there is no conflict of interests.

#### References

- Kakaei F, Asvadi Kermani T, Tarvirdizade K. A case report: Primary hydatid cyst of uterus. Int J Surg Case Rep. 2018; 42:67-9.
- Zeren S, Kesici U, Kesici S. Gluteal Hydatid Cyst: Report of a Case. Acta Med Iran. 2015;53(6):389-91.
- Eryilmaz MA, Eroglu C, Karabagli P, Çobankara OE. Gluteal hydatid cyst: Case report. Turkiye Klinikleri J Med Sci. 2010;30:1380-3.
- Sarkar S, Roy H, Saha P et al. Cystic echinococcosis: A neglected disease at usual and unusual locations. Trop Parasitol. 2017;7(1):51-55.
- Hona BN, Emami Yeganeh F. Gluteal Hydatid Cyst: Report of a Case from Iran. Iran J Parasitol. 2017;12(2):305-308.
- Sachar S, Goyal S, Goyal S, Sangwan S. Uncommon locations and presentations of hydatid cyst. Ann Med Health Sci Res. 2014;4(3):447-52.
- 7. Guraya SY, Alzobydi AH, Guraya SS. Primary extrahepatic hydatid cyst of the soft tissue: a case report. J Med Case Rep. 2012;6:404.
- Jarboui S, Hlel A, Daghfous A, Bakkey MA, Sboui I. Unusual location of primary hydatid cyst: soft tissue mass in the supraclavicular region of the neck. Case Rep Med. 2012;2012:484638.
- Dziri C, Haouet K, Fingerhut A, Zaouche A. Management of cystic echinococcosis complications and dissemination: where is the evidence? World J Surg. 2009;33(6):1266-73.
- Nazligul Y, Kucukazman M, Akbulut S. Role of chemotherapeutic agents in the management of cystic echinococcosis. Int Surg. 2015;100(1):112-4.
- Baraket O, Zribi R, Berriche A, Chokki A. A primary hydatid cyst of the gluteal muscle. Tunis Med. 2011;89(8-9):730-1.

- Gürbüz B, Baysal H, Baysal B, Yalman H, Yiğitbaşı MR. Isolated gluteal hydatid cyst. Turkiye Parazitol Derg. 2014;38(1):51-4.
- Sreeramulu PN, Krishnaprasad, Girish Gowda SL. Gluteal region musculoskeletal hydatid cyst: Case report and review of literature. Indian J Surg. 2010;72(Suppl 1):302-5.
- Haque F, Harris SH, Khan R, Abbas SZ. Primary hydatidosis of gluteus maximus. J Postgrad Med. 2006;52(4):300-1.
- Shoushtari S, Talaizadeh AH, Fazeli T, Rafiei A, Maraghi S, Jelowdar M. Muscular hydatidosis: A report of 3 cases. Pak J Med Sci. 2005;21:220–2.
- Soleimani H, Seifi M, Shemshadi M. A Primary Hydatid Cyst Infestation as Perianal Abscess: A Case Report. Journal of Isfahan Medical School. 2011;29:491–4.