

# High-Burden Metastatic Prostate Cancer Mimicking Lymphoma: A Case of Extensive Lymphadenopathy

Rahmat Cahyanur<sup>1</sup>, Dimas Priantono<sup>1</sup>, Andree Kurniawan<sup>2</sup>, Fakhri Rahman<sup>3</sup>, Lam Sihardo<sup>4</sup>, Monik Ediana Miranda<sup>5</sup>, Nur Rahadiani<sup>5</sup>, Endang Farihatul Izza<sup>6</sup>

<sup>1</sup>Department of Internal Medicine, Faculty of Medicine, Universitas Indonesia, Dr. Cipto Mangunkusumo General Hospital, Jakarta, Indonesia

<sup>2</sup>Department of Internal Medicine, Faculty of Medicine, Universitas Pelita Harapan, Tangerang, Banten, Indonesia

<sup>3</sup>Department of Urology, Faculty of Medicine, Universitas Indonesia, Dr. Cipto Mangunkusumo General Hospital, Jakarta, Indonesia

<sup>4</sup>Division of Digestive Surgery, Department of Surgery, Faculty of Medicine, Universitas Indonesia, Dr. Cipto Mangunkusumo General Hospital, Jakarta, Indonesia

<sup>5</sup>Department of Anatomical Pathology, Faculty of Medicine, Universitas Indonesia, Dr. Cipto Mangunkusumo General Hospital, Jakarta, Indonesia

<sup>6</sup>Faculty of Medicine, Universitas Indonesia, Dr. Cipto Mangunkusumo General Hospital, Jakarta, Indonesia

**Corresponding Author:** Rahmat Cahyanur, Department of Internal Medicine, Faculty of Medicine, Universitas Indonesia, Dr. Cipto Mangunkusumo General Hospital, Jakarta, Indonesia

**E-mail:** rahmat.cahyanur01@ui.ac.id

Received: 02, Nov, 2024

Accepted: 18, Nov, 2025

## ABSTRACT

Supradiaphragmatic lymphadenopathy is a rare finding in prostate cancer. The occurrence of multiple lymphadenopathies forming a conglomerate that resembles lymphoma is also rarely encountered in prostate cancer diagnosis. We present the case of a 71-year-old man who has experienced bilateral leg swelling in the last four months. Multiple lymphadenopathies were detected in the intra-abdominal and supradiaphragmatic regions, along with several metastatic bone lesions. Histopathological and immunohistochemical evaluations confirmed a diagnosis of prostate adenocarcinoma, not otherwise specified (NOS), with a Gleason score of 4+3=7, classified as grade group III, indicating high-volume metastatic prostate cancer. The patient was treated with docetaxel and anti-androgen therapy. His condition improved after eight cycles of chemotherapy, and his prostate-specific antigen (PSA) levels returned to normal.

**Keywords:** Metastatic prostate cancer; Lymphadenopathy; Chemotherapy; Hormonal therapy; Case report

## INTRODUCTION

Prostate cancer is the fifth most common malignancy found in men in Indonesia. Data from the National Referral Hospital showed that 52.2% of prostate cancer cases present at stage IV or with metastasis<sup>1</sup>. Common metastatic sites include bones, regional lymph nodes, liver, and lungs<sup>2</sup>. Metastasis to the peritoneal cavity is rarely seen<sup>3</sup>. Prostate cancer frequently involves regional lymph nodes, with metastasis typically spreading through the lymphatic system involving obturator, internal iliac, external iliac, presacral, and para-aortic nodes. However, lymph node involvement above the

diaphragm is uncommon.<sup>4</sup> We present the case of a 71-year-old male patient with prostate cancer presenting initially with bilateral leg edema, multiple lymphadenopathies extending above the diaphragm, and peritoneal carcinomatosis.

## Case presentation

A 71-year-old male patient was referred to the medical oncology clinic with bilateral lower extremity edema for the past four months. He denied experiencing fever, night sweats, weight loss, abdominal pain, or hematochezia, but mentioned occasional difficulty in fully emptying his bladder and

DOI: 10.18502/ijhoscr.v20i1.21019

Copyright © 2026 Tehran University of Medical Sciences. This work is licensed under a Creative Commons Attribution-Noncommercial 4.0 International License (<http://creativecommons.org/licenses/by-nc/4.0>). Non-commercial uses of the work are permitted, provided the original work is properly cited.

experiencing dribbling at the end of urination. He reported that he had history of prostate hyperplasia seven years ago and received prostate reduction treatment, which had improved his symptoms at the time.

On physical examination, the patient was fully conscious, with a blood pressure of 136/77 mmHg, a heart rate of 87 beats per minute, a respiratory rate of 16 breaths per minute, and a temperature of 36.7°C. A firm 1.5 cm left supraclavicular lymphadenopathy was palpated, but no abdominal masses were detected. Bilateral leg edema was found, with no tenderness or erythema.

A Doppler ultrasonography of the lower extremities revealed subcutis edema and thrombus in the femoral vein at the inguinal level. Abdominal CT scan showed multiple lymphadenopathies that conglomerated in the abdominal paraaortic, right and left inguinal, right and left iliac, as well as bilateral hydronephrosis, and enlargement of the prostate. A follow-up Prostate-Specific Membrane Antigen Positron Emission Tomography/Computed Tomography (PSMA PET CT scan) detected an irregular mass in the prostate infiltrating the right seminal vesicle and bladder neck. Multiple lymphadenopathies were identified in perivascular, left inferior-supraclavicular jugular, left infraclavicular, paraoesophageal, paraaortic, aortocaval, pericaval, bilateral para iliac communis, bilateral internal and external iliac, and bilateral internal obturator. Additionally, bone metastases lesions were found in the bilateral caput humerus, right scapula, posterior and lateral costae VI-VII, sacral, pelvic and both femurs (as shown in Figure 1). Laboratory tests revealed anemia with a hemoglobin level of 8.8 g/dL, serum urea at 44.9 mg/dL, serum creatinine at 2.1 mg/dL, and D-dimer level at 2,630 mg/dL. The lactate dehydrogenase (LDH) level was within normal limits at 216 U/L, and the PSA was elevated at 165 ng/mL. The patient subsequently underwent a laparoscopic biopsy of the intra-abdominal mass, prostate biopsy, and DJ stent insertion. Histopathological findings of intra-abdominal mass biopsy showed poorly differentiated carcinoma of unknown origin. Tumor cells form a solid structure with connective tissue stroma in between. Tumor cells have round/oval

nuclei, pleomorphic, vesicular nuclei with prominent nucleoli, and eosinophilic cytoplasm. Some of the tumor cells show hyperchromatic nuclei with smaller size and eosinophilic cytoplasm. Mitosis is observed. Fibrotic stroma is infiltrated with chronic inflammatory cells. Immunohistochemical examination showed negative results for CK7, CK20, and chromogranin. In contrast, Prostatic Acid Phosphatase (PSAP) expression was diffusely positive in the cancer cells, also AMACR positive and AR positive, which indicate a prostate origin (Figure 2). The prostate biopsy examination confirmed the presence of prostate adenocarcinoma, not otherwise specified (NOS), with a Gleason score of 4+3, classified as grade group III.

The patient was then scheduled for a combination treatment involving Docetaxel chemotherapy along with anti-androgen therapy. After completing eight cycles of Docetaxel prednisone chemotherapy along with anti-androgen therapy, the edema reduced, and the PSA level decreased to 1.16 ng/mL (Figure 3).

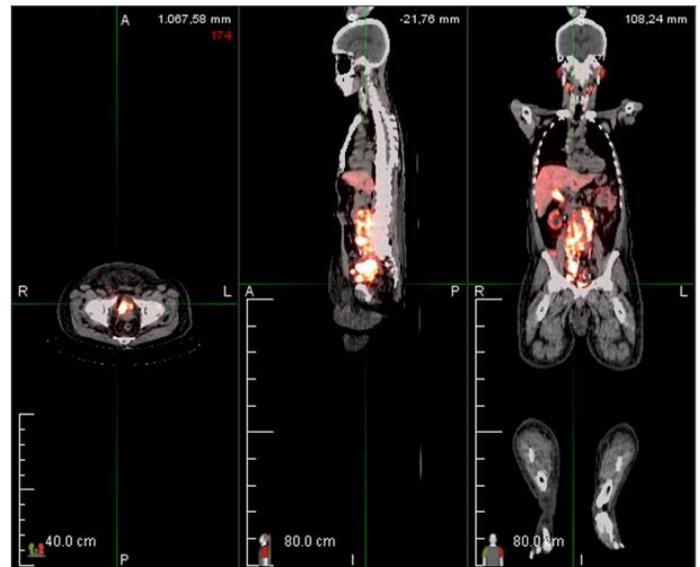

Figure 1. PSMA PET CT scan revealed increased uptake in the prostate, multiple lymphadenopathies, and multiple bone lesions

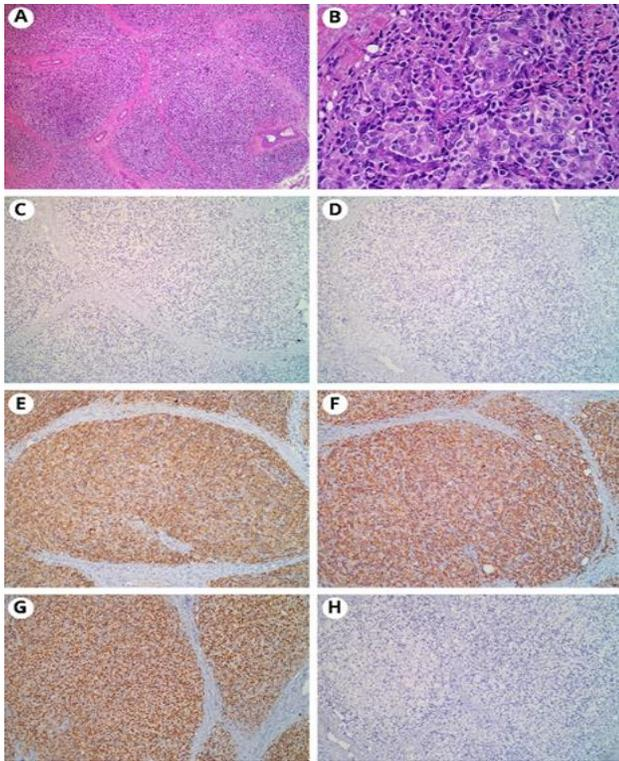

Figure 2. Representative images of patient (A) HE 40x, (B) HE 400x, (C) negative CK7 expression in (IHC 100x), (D) negative CK20 expression (IHC x100), (E) positive PSAP expression (IHC x100), (F) positive AMCR expression (IHC x100), (G) positive AR expression (IHC x100), and (H) negative chromonin expression (IHC x100)

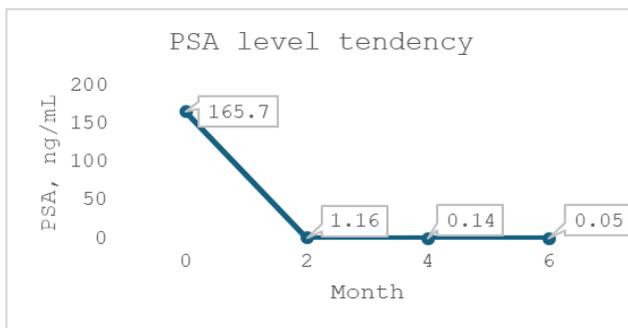

Figure 3. PSA level tendency during treatment showed markedly reduced and sustained after initiation of treatment with hormonal chemotherapy.

## DISCUSSION

In this case, the patient initially presented with leg edema resulting from bilateral iliac and inguinal lymphadenopathy compressing the venous vessels. He did not complain of any symptoms and signs suggestive of lymphoma such as B symptoms or prolonged fever. PET CT scan revealed multiple lymphadenopathies in the perivascular region, left inferior supraclavicular, left infraclavicular, paraoesophageal, paraaortic, aortocaval, pericaval, bilateral common iliac, and bilateral internal and external iliac, as well as bilateral internal obturator regions. Initially, the picture of lymph node spread in this case was more likely a lymphoproliferative disorder (lymphoma), infection, or collagen disease<sup>5</sup>. This pattern of lymph node involvement is uncommon in prostate cancer, as bones are typically the most frequently involved organs in prostate cancer metastasis. Moreover, supradiaphragmatic lymph node involvement, particularly in the jugular and suprailiac area, is rarely observed<sup>2, 4</sup>. Generally, such rare metastatic lesions occur alongside bone metastases. Prostate cancer metastasis is initially thought to occur hematogenously through the inferior vena cava, which may explain the frequent involvement of regional lymph nodes. Another hematogenous route could involve the venous system from the prostate to the spine, potentially spreading to the thoracic region<sup>4</sup>. The presence of a bulky intra-abdominal mass in this case could also resemble lymphoma. Prostate cancer generally progresses slowly, although in some cases, it can become aggressive. Up to this point, there has been one case report by Mahjoubi et al.<sup>6</sup> documenting a similar case, reporting an 85-year-old man with a pelvic mass resembling intra-abdominal lymphoma. Based on these findings, the medical team initially suspected lymphoma and decided to obtain representative samples from the intra-abdominal lymph nodes. However, the normal LDH levels and elevated PSA levels in this patient were inconsistent with lymphoma. Ultimately, histopathological results confirmed the diagnosis of high-volume metastatic prostate cancer. Immunohistochemistry examination in this case helped establish the diagnosis. The positive PSAP supports the fact that the cancer cells originated from the prostate. PSAP

immunohistochemical staining is important in cases of metastatic adenocarcinoma in the abdominal cavity, with multiple lymph node involvement<sup>5,7</sup>. The Gleason score for this case is 4+3=7, which is classified as grade group III, placing it in the intermediate category with a five-year recurrence-free rate of 65%. Grade group III has a higher mortality risk compared to grade group I (HR 6.0 relative to grade group I)<sup>8,9</sup>.

This case is classified as high-volume metastatic prostate cancer according to the CHARTED criteria, which include the presence of  $\geq 4$  bone metastases with  $\geq 1$  lesion outside the vertebrae and pelvis<sup>10,11</sup>. The treatment for this patient consisted of docetaxel chemotherapy in combination with anti-androgen therapy. The CHARTED study supports this approach, showing that early chemotherapy combined with anti-androgen therapy leads to improved median overall survival (13.6 months) compared to anti-androgen therapy alone<sup>11</sup>. Following eight cycles of docetaxel and prednisone chemotherapy along with anti-androgen therapy, the patient improved, with reduced leg edema and decreased PSA levels. Additionally, the patient received regular bisphosphonate therapy to manage the bone metastases.

This was a challenging case for the medical team. There was initially suspicion of intra-abdominal lymphoma, so medical oncology and digestive surgery evaluation were undertaken. The location of the mass was mainly in the abdomen so laparoscopic biopsy was performed. When the pathologist reported suspicion of a prostate mass, a prostate biopsy by the urologist was carried out. The pathologist's foresight in evaluating histopathology and immunohistochemistry is important in this case. Appropriate diagnosis gives the medical oncologist a chance to treat the patient based on the latest guidelines, which provides a better chance of therapeutic success.

Based on these case findings, it is important to keep in mind that in patients with multiple lymphadenopathies without the typical signs and symptoms of lymphoma, prostate malignancy should be considered a possible differential diagnosis. PSAP examination is important in such

cases to confirm or rule out malignancy that originated from prostate<sup>5,7</sup>.

## CONCLUSION

Metastatic involvement of supradiaphragmatic lymph nodes is a rare clinical manifestation in prostate cancer. Multiple bulky and conglomerated lymphadenopathies in the pelvic cavity can also resemble lymphoma, thus histopathological examination plays a crucial role in diagnosing atypical cases. This case was classified as high-volume prostate cancer and was initially treated with chemotherapy and antiandrogen therapy.

## REFERENCES

1. Safriadi F, Novesar AR. Five-Year Profiles of Prostate Cancer Patients in A Tertiary Hospital in Indonesia. *Maj Kedokt Bdg*. 2021;53(2):101-6.
2. Gandaglia G, Abdollah F, Schiffmann J, et al. Distribution of metastatic sites in patients with prostate cancer: A population-based analysis. *Prostate*. 2014;74(2):210-6.
3. Delchambre E, Rysselink S, Pairet G, et al. Isolated peritoneal carcinomatosis in prostate cancer: from a successful hormonal management to a review of the literature. *Future Sci OA*. 2021;7(6):FSO707.
4. Vinjamoori AH, Jagannathan JP, Shinagare AB, et al. Atypical Metastases From Prostate Cancer: 10-Year Experience at a Single Institution. *AJR Am J Roentgenol*. 2012;199(2):367-72.
5. Cetin B, Cetin Z, Buyukberber S, et al. Generalized lymphadenopathy: unusual presentation of prostate adenocarcinoma. *Case Rep Urol*. 2011;2011:439732.
6. Mahjoubi Z, Bibi M, Hedhli H, et al. A case report of prostate cancer presenting as a symptomatic pelvic mass mimicking lymphoma. *Int J Surg Case Rep*. 2020;77:483-5.
7. Szwed EA, Sliesoraitis S, Nguyen TC, et al. New primary malignancy masquerading as metastatic prostate adenocarcinoma. *Case Rep Oncol Med*. 2015;2015:358572.
8. Berney DM, Beltran L, Fisher G, et al. Validation of a contemporary prostate cancer grading system using prostate cancer death as outcome. *Br J Cancer*. 2016;114(10):1078-83.
9. Carter HB, Partin AW, Walsh PC, et al. Gleason score 6 adenocarcinoma: should it be labeled as cancer?. *J Clin Oncol*. 2012;30(35):4294-6.
10. Shiota M, Terada N, Saito T, Yet al. Differential prognostic factors in low- and high-burden de novo metastatic hormone-sensitive prostate cancer patients. *Cancer Sci*. 2021;112(4):1524-33.

11. Sweeney CJ, Chen YH, Carducci M, et al. Chemohormonal Therapy in Metastatic Hormone-Sensitive Prostate Cancer. *N Engl J Med.* 2015;373(8):737-46.